Comparison of the Efficacy of Amniotic Membrane Transplantation, Topical Water-Based Propolis Extract, Corticosteroid and Antibiotic Use in Different Combinations on Subacute Corneal Alkali Burns in Rabbits^{[1][2]}

Zeynep BOZKAN ^{1,a} Ali BELGE ^{1,b} Murat SARIERLER ^{1,c} Recai TUNCA ^{2,d} Rahime YAYGINGÜL ^{1,e} Emrah İPEK ^{2,f}

⁽¹⁾ A part of this research was presented as an oral presentation at the 16th National/2th International Congress of Veterinary Surgery, September 20-23, 2018, Cyprus

^[2] This study was supported by the Adnan Menderes University Scientific Research Projects Unit (VTF-15056) in Turkey

¹ Department of Surgery, Faculty of Veterinary Medicine, Adnan Menderes University, TR-09016 Aydin - TURKEY

² Department of Pathology, Faculty of Veterinary Medicine, Adnan Menderes University, TR-09016 Aydin - TURKEY ^a ORCID: 0000-0003-4233-6496; ^b ORCID: 0000-0003-3346-6926; ^c ORCID: 0000-0002-0822-3351; ^d ORCID: 0000-0003-0004-7485

e ORCID: 0000-0001-7402-9031; f ORCID: 0000-0002-5247-5222

Article ID: KVFD-2019-21976 Received: 04.02.2019 Accepted: 01.07.2019 Published Online: 07.07.2019

How to Cite This Article

Bozkan Z, Belge A, Sarierler M, Tunca R, Yaygingül R, İpek E: Comparison of the efficacy of amniotic membrane transplantation, topical waterbased propolis extract, corticosteroid and antibiotic use in different combinations on subacute corneal alkali burns in rabbits. *Kafkas Univ Vet Fak Derg*, 25 (6): 825-833, 2019. DOI: 10.9775/kvfd.2019.21976

Abstract

Investigation of the superiority of the usage of propolis extract, amniotic membrane transplantation, corticosteroid and antibiotic both separately and in different combinations was aimed. A total of 40 (20 male, 20 female) New Zealand breed rabbits weighing 2.5-3.0 kg were used in the study. The rabbits were divided into 5 groups on day 7 of alkali burn injury. Amniotic membrane transplantation was applied to 3 groups and each one of these 3 groups had different local medications as 1% water-based propolis extract (AMN+PRP), dexamethasone and tobramycin (AMN+AC) and only tobramycin (AMN+A). The other two groups, which were not performed amniotic membran transplantation, were either treated with propolis (PRP) or left as a control. The defect area results obtained from AMN+PRP group were lower than AMN+A group, and both AMN+PRP and control group at the day 9 and day 14, respectively ($P\leq0.05$). In the measurements made after the second week, AMN+PRP group showed significantly better results in all weeks in terms of defect area ($P\leq0.05$). Corneal thickness was found to be lower in all groups treated with amniotic membrane than in the other groups (P<0.05). This study aimed to find treatment effectiveness of combining the amniotic membrane with propolis, especially as an anti-inflammatory agent comparing to corticosteroids, and it was decided the outcomes can be improved on the further studies..

Keywords: Rabbit, Cornea, Chemical corneal burn, Amniotic membrane, Propolis

Tavşanlarda Korneanın Subakut Alkali Yanıklarında Amniyotik Membran Transplantasyonu, Topikal Su Bazlı Propolis Ekstraktı, Kortikosteriod ve Antibiyotiğin Farklı Kombinasyonlarda Kullanımının Etkinliğinin Karşılaştırılması

Öz

Propolis ekstraktı, amniotik membran transplantasyonu, kortikosteroid ve antibiyotiğin ayrı ayrı ve farklı kombinasyonlarda kullanımının üstünlüğünün araştırılması amaçlandı. Çalışmada, 2.5-3.0 kg ağırlıkta toplam 40 Yeni Zelanda ırkı tavşan kullanıldı. Tavşanlar alkali yanık oluşturulmasının 7. gününde 5 gruba ayrıldı. Üç gruba amniyotik membran tranplantasyonu yapıldı ve bu gruplardan birine %1 su bazlı propolis ekstraktı (AMN+PRP), birine deksametazon ile tobramisin (AMN+AK), diğerine de sadece tobramisin (AMN+A) lokal olarak uygulandı. Diğer iki gruba amniyotik memran transplantasyonu yapılmadı, propolis ile tedavi edildi (PRP) veya kontrol olarak bırakıldı. AMN+PRP grubundan elde edilen defekt alanı sonuçları 9. günde AMN+A grubundan 14. günde hem AMN+A hem de kontrol grubundan daha düşüktü (P<0.05). İkinci haftadan sonraki ölçümlerde AMN+PRP grubu defekt alanı bakımından tüm haftalarda daha iyi sonuç verdi (P<0.05). Korneal kalınlık sonuçları ise amniotik membran ile tedavi gören tüm gruplarda düşüktü (P<0.05). Bu çalışmada, amniotik membranın propolisle kombine edilmesinin, özellikle kortikosteroidlerle karşılaştırıldığında antienflamatuar bir ajan olarak, tedavi etkinliğinin belirlenmesi amaçlandı ve sonuçların ileriki çalışmalarda geliştirebileceği kanısına varıldı.

Anahtar sözcükler: Tavşan, Kornea, Kimyasal korneal yanık, Amniotik membran, Propolis

İletişim (Correspondence)

- +90 256 2470700 Fax: +90 256 2470720
- Zbozkan@adu.edu.tr

INTRODUCTION

Cornea is a transparent and avascular barrier between the eye and environment that allows the light coming into inside. However, corneal respond to the pathologies usually comes out as corneal edema, opacity and neovascularization; and adversely affects vision quality. Protecting the transparency of the cornea following pathologies is one of the most important goals of corneal treatment ^[1]. Many studies have been done, and many methods have been tried for many years to keep the vision clarity. These methods include medical treatment options for superficial defects and surgical methods such as corneal and conjunctival graft, third eyelid flap application, tissue adhesives, contact lenses, corneal-scleral transposition, autogenous/ homologous corneal graft, use of synthetic stitch materials, trans-plantation of amniotic membrane or other organic materials for deeper defects [1-4].

Amniotic membrane is the inner layer of placenta that provides hemostasis ^[5,6]. It has avascular nature including antiangiogenic factors and inhibiting proteinase activity, and so it reduces neovascularization and fibrosis, and induces epithelization when it is transplanted to the cornea ^[2,5,7-10].

Propolis has been used in various parts of the world for treatments because of its antibacterial, antifungal, antiviral, anti-inflammatory, antitumoral, immunostimulatory and regenerative effects on tissues in recent years ^[11-16]. Local application of the propolis extract has been proposed as an effective treatment options for corneal neovascularization because it suppress the angiogenesis ^[17].

Using the amniotic membrane for repairing corneal defects has long been known. However, its effectiveness is still controversial. This study aimed to compare the clinical efficiency of amniotic membrane combined with topical propolis extract, topical antibiotic and corticosteroid. Also, investigation of anti-inflammatory effect of the propolis was the priority for the study to find an alternative to corticosteroid usage, because of threatening complications.

MATERIAL and METHODS

Ethical Approval

The study design was approved by Adnan Menderes University Animal Experiments Local Ethics Committee (HADYEK) on 9.10.2014 and numbered 64583101/2014/172.

Animal Studied

A total of 40 (20 male, 20 female) New Zealand breed rabbits weighing 2.5-3.0 kg were used in the study. During the test period, animals were housed in transparent polycarbonate cages with a temperature of 22°C, 50-70% humidity and 12/12 h of light/dark conditions and feeded *ad libitum*. Before the trial, 15 days of acclimatization and standard clinical and ophthalmological examinations executed.

Experimental Design

All rabbits were anesthetized with 2.5 mg/kg xylazine HCl and 20 mg/kg ketamine HCl, and topical anesthesia of the eyeball was achieved by using 0.5% proparacaine HCl. The 6 mm wide filter paper which was soaked in 1 N NaOH, was held on the cornea of the right eye for 1 min to form the alkali burn and immediately after the eye was washed with a sterile eye wash solution. Before the trial groups assignation, 7 days was waited for the burn lesion become subacute form. Waiting period to create subacute lesion was decided based on the references ^[18-20].

To prevent possible effect of gender, 4 males 4 females rabbit randomly assigned to the groups as following *Table 1*;

Amniotic Membrane Preparation and Transplantation

A placenta from healthy dog cleaned flushed with saline solution containing 50 μ g penicillin (1000 IU)/mL, 20 μ g/mL streptomycin, 100 μ g/mL neomycin, and 2.5 mg/mL amphotericin B. Amniotic membrane was then separated and placed on nitrocellulose paper of 5x5 cm pieces with epithelial surface up, and stored in 99% glycerin at room temperature (as described before ^[3]). Fifteen days after the amniotic membrane obtained, it was transplanted to the rabbits.

Clinical Ophthalmological Examinations

Reflex tests (pupillary, threat, dazzle and palpebral were scored as positive, weak and negative), corneal defect area measurement (using Photoshop software following calibration of the pictures), corneal thickness measurement (POCKET II Pachymeter, Quantel Medical, USA), corneal opacity scoring (scored between 0-3 as indicated by Lee et al.^[18]), corneal neovascularization scoring, conjunctival examination, fluorescein staining and Shirmer I tear test were performed on postoperative day 1, 3, 5, 7, 9 and 14 days and then once a week until the end of 12th week.

Histopathological Examination

Rabbits were euthanized with high dose isoflurane on the 14th days of post-alkali burn (two animals from each group)

Table 1. Study g	iroups							
Group	Procedure							
Control	Saline							
AMN+A	Amniotic membrane transplantation + Topical* antibiotic ¹							
AMN+AC	Amniotic membrane transplantation + Topical* antibiotic ¹ + Topical* corticosteroid ²							
AMN+PRP	Amniotic membrane transplantation + Topical* water- based propolis extract, 1%							
PRP	PRP Topical* water-based propolis extract, 1% ³							
of the trial; ¹ To Dekort® Eye Dr	PRP Topical* water-based propolis extract, 1% ³ * All topical applications were administered 2 drops 3 times a day until the end of the trial; ¹ Tobrased® Eye Drop (tobramycin 0.3%, Bilim Drug Company); ² Dekort® Eye Drop (dexamethasone 0.5%, Deva Drug Company); ³ Eğriçayır® Water-Based Propolis 33% (Diluted to 1% when using)							

and at the end of experiment (six animals from each group). For histopathological examination, the eyeballs were extirpated and fixed in Bouin's solution for 24-48 h. After fixation, the tissues were embedded in paraffin, sectioned in 4 μ m thickness and stained with hematoxylineosin (H-E). The tissue sections were examined under light microscopy.

Statistical Analysis

Statistical analysis of the data was performed using the SPSS 22 statistical package program (Inc., Chicago, II, USA). Statistical analysis of STT, defect area, fluorescein and corneal thickness determined by measurement; In order the dimensional differences of the corneal defects would not affect the results, all the data were initially accepted as 100 and the proportional recovery level was determined. The normal distribution of these parameters was investigated by Kolmogorov-Smirnov test and the differences between the group means of these parameters were compared using the one-way ANOVA test. The significance control of the differences between the groups was done by Duncan multiple comparison test. The differences between the mean scores of the parameters determined by scoring (conjunctival examination, corneal opacity, neovascularization) were compared using the Kruskal-Wallis test. Bilateral comparisons were made with Mann-Whitney

U test. Reflexes were compared between groups by using Chi-square test.

RESULTS

Since the defects covered a small portion of the cornea and was not sized to precisely prevent vision, reflexes were not disappeared in any rabbit during the trial, and no difference was found associated with recovery or treatment. Also, there was no statistically significant difference in terms of opacity and neovascularization scores.

Fluorescein staining could not be obtained properly due to the placed membrane in groups where amniotic membrane was placed. No statistical difference was found in the analysis of the data obtained from the control group and the PRP group in any stages of the study. Therefore, visible size of corneal defect without staining were evaluated.

For the parameters determined by the measurement, since the other results obtained from the measurements on the intermediate days were not very different, the statistical results of the first two weeks on the 0, 5, 9 and 14 days were mentioned (*Fig. 1*).

There was no difference between the groups in the

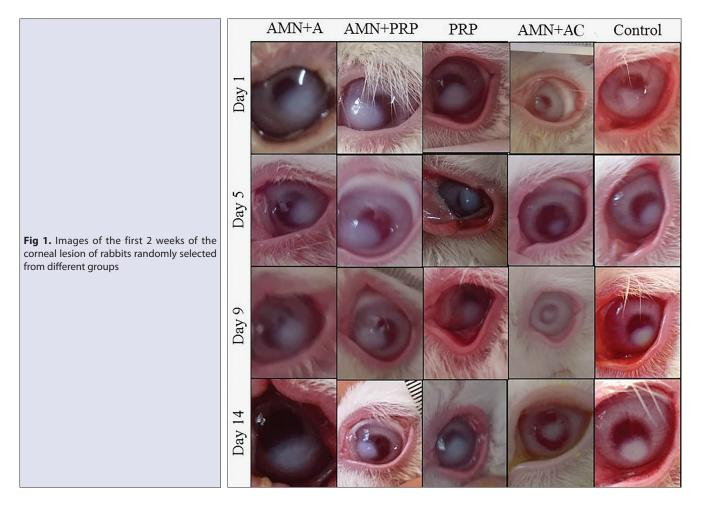

Groups		Day 0		Day 5		Day 9	Day 14		
	n	X±Sx	n	X±Sx	n	X±Sx	n	X±Sx	
Control	8	100±0	8	160.14±44.22	8	196.27±64.99	8	174.59±46.98	
PRP	8	100±0	8	123.26±16.99	8	152.84±19.64	8	118.44±14.04	
AMN+PRP	7	100±0	7	106.10±7.13	7	105.20±26.28	7	85.46±12.49	
AMN+A	7	100±0	7	104.13±10.48	7	98.49±11.86	7	91.39±7.94	
AMN+AC	7	100±0	7	109.03±11.8	7	84.82±16.98	7	98.02±23.43	
þ		-		-		-		-	

Groups		Day 0		Day 5		Day 9	Day 14		
	n	X±Sx	n	X±Sx	n	X±Sx	n	X±Sx	
Control	8	100±0	8	93.21±2.28	8	89.17±2.45 ^{ab}	8	87.65±2.93ª	
PRP	8	100±0	8	95.49±0.97	8	88.82±2.31 ^{ab}	8	84.08±2.96 ^{ab}	
AMN+PRP	7	100±0	7	91.81±1.60	7	82.06±2.81 ^b	7	77.43±3.20 ^b	
MN+A	7	100±0	7	96.76±1.27	7	92.63±1.62ª	7	89.73±1.99ª	
MN+AC	7	100±0	7	95.15±1.23	7	87.45±2.01 ^{ab}	7	82.90±2.89 ^{ab}	
þ		*		-		*		*	

C		Day 0		Day 5		Day 9	Day 14		
Groups	n	X±Sx	n	X±Sx	n	X±Sx	n	X±Sx	
Control	8	100±0	8	121.56±5.77°	8	128.02±6.24ª	8	124.52±5.89	
PRP	8	100±0	8	111.76±7.42 ^{ab}	8	114.05±10.25 ^{ab}	8	112.97±10.98	
AMN+PRP	7	100±0	7	104.98±2.59 ^b	7	110.80±5.31ªb	7	110.27±5.40	
AMN+A	7	100±0	7	99.59±1.75 ^b	7	100.19±2.20 ^b	7	99.48±2.14	
AMN+AC	7	100±0	7	101.64±1.21 ^b	7	100.47±1.38 ^b	7	99.33±2.09	
Р		-		*		*		-	

evaluation of the data obtained from Shirmer tear test until the 14th day (*Table 2*).

As shown in *Table 3*, the results of AMN + PRP were significantly lower than AMN + A on 9^{th} day, and control and AMN + A group on 14^{th} day (P<0.05).

As shown in *Table 4*, the results of corneal thickness measurement from all of AMN groups at 14^{th} day were found to be significantly better on the 5^{th} and 9^{th} day than the control group (P<0.05).

Histopathologically, at 2nd week post-alkali burn, diffuse corneal edema was observed in all groups. Collagen lamellae were separated into a fine feltwork of pale-staining fibrils. It was noted that the corneal epithelium desquamated

and ulcers were formed in the defect area. There was an accumulation of neutrophil leukocytes around the limbal vessels in the control group. In AMN + A, AMN + PRP and PRP groups, there was also seen neovascularization and mild neutrophil leukocyte infiltrations in the superficial 1/3 part of the stroma. In AMN + AC groups, neovascularization accompanied by moderate neutrophil leukocyte infiltrations was observed in the superficial 1/2 part of the stroma.

Reflex examinations were scored normal in almost all rabbits and no difference was found between the treatment groups. In terms of opacity and neovascularization, opacity scores showed statistically significant difference. AMN + PRP were significantly better than the other groups after 8 weeks. In the twelfth week, the results obtained from the

BOZKAN, BELGE, SARIERLER TUNCA, YAYGINGÜL, İPEK

		AMN+A	AMN+PRP	PRP	AMN+AC	Control
	Week 2	*		O	9	
Fig 2. Images of between Week 2 and 12 of the corneal lesion of rabbits randomly	Week 4			C)	3	0
selected from different groups	Week 8			6		O
	Week 12	0	0			0

Table 5. Shirmer teo	Table 5. Shirmer tear test results between week 2 and 12									
Groups	Week 2		Week 4			Week 8	Week 12			
	n	X±Sx	n	X±Sx	n	X±Sx	n	X±Sx		
Control	8	174.59±46.98	6	171.79±37.09ª	6	122.32±46.13	6	105.83±48.92		
PRP	8	118.44±14.04	6	89.80±13.92 ^b	6	82.88±12.22	6	52.98±6.69		
AMN+PRP	7	85.46±12.49	5	75.76±12.12 ^b	5	85.40±23.85	5	60.36±20.53		
AMN+A	7	91.39±7.95	5	80.34±6.95 ^b	5	65.86±7.95	5	74.38±8.73		
AMN+AC	7	98.01±13.43	5	71.42±11.02 ^b	5	79.92±12.81	5	82.32±4.18		
Р		-		*	-		-			
* Differences betwe	en the me	ean indicated by different	letters in	the same column are sign	ificant (P	<0.05)				

control and the AMN + AK group were found to be similar to the AMN + PRP (*Fig. 2*).

4th week onwards. The results from all of AMN groups was found that was lower than the other groups.

As shown in the following table (*Table 5*), the statistical difference of the data obtained from Schirmer tear test on the 4^{th} week was interpreted as unrelated to treatment (P<0.5).

Defect area results (*Table 6*) was significantly better in AMN + PRP the group than other groups for all weeks (P<0.5).

As shown in corneal thickness measurements (*Table 7*), higher results were obtained in the PRP group from the

To evaluate the effects of treatments on wound healing, the eye sections were examined histopathologically at 12th-week post-alkali burn. In the control group, corneal ulcer extending into the outer third of the stroma was observed in the defect area. The ulcer area was filled with fibroblast proliferation and fine collagen fibers (*Fig. 3*). Scattered polymorphonuclear leukocytes infiltration between connective tissue cells was seen. At the base of the ulcer, there were new vessel formation and moderate

Groups		Week 2		Week 4		Week 8	Week 12		
	n	X±Sx	n	X±Sx	n	X±Sx	n	X±Sx	
Control	8	87.64±2.93ª	6	75.48±4.05°	6	63.75±4.42 ^{bc}	6	55.43±4.62 ^{bc}	
PRP	8	84.08±2.97 ^{ab}	6	78.68±3.64 ab	6	68.20±4.80 ^{ab}	6	59.84±4.82 ^{ab}	
MN+PRP	7	77.43±3.20 ^b	5	67.06±4.65 ^b	5	51.20±7.14°	5	43.58±7.53°	
AMN+A	7	89.73±1.99ª	5	87.72±3.13 ab	5	79.89±2.93 ª	5	72.43±2.84ª	
AMN+AC	7	82.90±2.89 ^{ab}	5	76.55±4.03 ab	5	62.29±3.19 ^{bc}	5	53.00±2.45 bc	
þ		*		*		**		**	

Groups		Week 2		Week 4		Week 8	Week 12		
	n	X±Sx	n	X±Sx	n	X±Sx	n	X±Sx	
Control	8	124.52±5.89	6	121.69±7.51 ab	6	102.30±5.17 ^{ab}	6	91.49±3.99 ab	
PRP	8	112.97±10.98	6	139.19±13.59°	6	112.19±12.93ª	6	101.52±10.99°	
AMN+PRP	7	110.27±5.40	5	100.61±5.31 bc	5	85.84±5.53 ^b	5	72.00±3.17 ^{bc}	
AMN+A	7	99.48±2.14	5	93.44±3.729°	5	86.75±1.02 ^b	5	76.28±1.71 ^{bc}	
AMN+AC	7	99.33±2.09	5	93.87±3.15°	5	81.08±3.86 ^b	5	70.52±1.34°	
Р		-		**		*		**	

an indicated by different letters in the same column are signific Differen

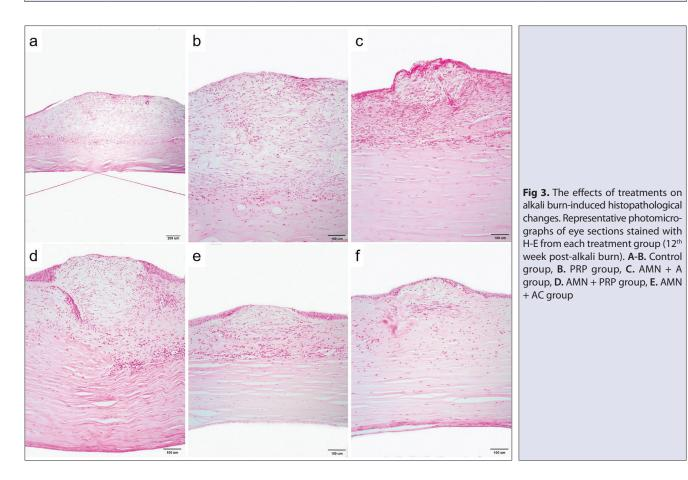

polymorphonuclear leukocytes infiltration extending from limbus toward to the defect area.

Treatments with AMN + A, AMN + PRP, AMN + AC or PRP was determined to accelerate the wound healing process. The majority of the defect area was filled with mature granulation tissue. In the defect area, immature connective tissue cell (fibroblast) proliferation and new vessel formations were also seen. The corneal epithelium at the edges of the defect was hyperplastic and the ulcer surface was covered with a single layer of squamous epithelium. There was no difference in the severity of inflammatory changes between AMN + A, AMN + PRP, PRP, and control group. In AMN + AC group, mild polymorphonuclear leukocyte infiltrations were observed in the defect area and the severity of inflammatory changes was lower than that in the control group. It was detected that treatments with AMN + AC and AMN + PRP were diminished the size of the defect area compared to the control group. There was no difference in the size of the defect area between AMN+A, PRP, and the control group.

DISCUSSION

Effectiveness of corneal graft surgery has been widely proven ^[19-24]. According to literature information, the amniotic membrane promotes epithelialization, reduces inflammation, neovascularization, fibrosis and pain, acts as a substrate for cell growth and biological bandage and, shows antimicrobial effects ^[5,9-10,25]. Considering all of these, to compare anti-inflammatory and anti-microbial effect of topical propolis treatment following amniotic membrane transplantation with topical antibiotic and corticosteroids usage without any debridement in the subacute alkali burns of the cornea was aimed in this study.

Some clinical data suggests that the amniotic membrane shows anti-angiogenic effects on the cornea [20], and neovascularization ^[26,27] and an effective treatment option of corneal lesions of the horse ^[2,28], dog ^[29], cat ^[3], rabbit ^[7] and humans ^[10,30-32]. In the present study, no statistically significant difference was found between the first two weeks in terms of opacity and neovascularization scores, but after the second week opacity significantly decreased from 8th to 12th weeks in AMN + PRP group. On the 12th week, opacification in the control group and AMN + AC group was similar to the AMN + PRP group. In PRP group and AMN + A group, opacity scoring was high in all weeks compared to the other groups. These findings were assessed as that usage of AMN + A or PRP would not provide efficient contribution to the regression of opacity. And when looked dissenting investigations, some researchers stated that the amniotic membrane transplantation is ineffective, even exacerbating, in reducing inflammation, opacity and neovascularization especially in the early phases of the corneal alkali burn lesion [33]. Our results might be interpreted as that combining the amniotic membrane with propolis

might accelerate the reducing of the opacity but might not affect the final outcome.

Because of the controversial usage of the amniotic membrane ^[32,34-36], most researchers have investigated an adjuvant therapy which can be used with it. Corticosteroids are powerful tools to prevent scarring and to preserve transparency in some forms of keratitis, uveitis, conjunctivitis, scleritis/episcleritis ^[37]. There are many studies using topical or systemic steroids after amniotic membrane transplantation ^[30,31,38,39]. However, there are some researchers reporting that corneal ulcers could be treated only with adjuvant systemic immunosuppressive therapy ^[30].

Propolis is a substance that has been suggested which has regenerative, antibacterial, antifungal, antiviral, antiinflammatory, antitumoral, immunostimulatory effects on tissues [11-16]. In the present study, almost no signs of severe inflammation and chemosis were observed in the eye and surrounding tissues. The results of Shirmer tear test obtained from the control group at the 4th week were found to be significantly higher however; this difference was not found determinative in terms of healing process. Also, since the defect area did not have enough space to block the view, the reflexes were not completely lost in any rabbit during the study. In addition, the results of the reflex examinations of all groups were almost identical. In the initial measurements, the reflexes scored as week improved in a short time by regressing of schemosis; and were not associated with anti-inflammatory treatment or healing.

Some researchers have suggested that propolis extract would be effective when applied locally for the treatment of corneal neovascularization due to its angiogenesis suppressive effect ^[17]. Hepşen et al.^[40] confirmed this hypothesis and reported that topical application of waterbased extract of propolis in the rabbits with corneal defect of the-silver nitrate had an inhibitory effect on corneal neovascularization. Also some researchers stated that in rabbits with chemical corneal injuries, topical application of propolis ^[14] or, caffeic acid phenethyl ester which is the active ingredient of propolis ^[41], has equal effect with topical dexamethasone usage in terms of suppressing corneal neovascularization.

In this study, the results of defect area from AMN + PRP group were significantly lower than AMN + A on 9th day, and control and AMN + A group on 14th day. In the following weeks, the AMN PRP group showed significantly better results. The control group showed slow improvement than AMN + PRP group until 4 weeks; in the following weeks the recovery in the AMN + A group was found to be significantly weak. However, some studies suggested that amniotic membrane has little effect on wound healing, neovascularization and inflammation following acute ocular surface burns, as well as on improvement of vision ^[34,42-45]. There are some investigators suggesting

that the efficiency of the amniotic membrane equal to umbilical cord serum^[36]. Another study stated that chondrocyte derived extracellular matrix in corneal alkaline burns gave better results than human amnionic membrane on corneal neo-vascularization, opacity and stromal changes^[46]. However, when the present study findings were evaluated, it was observed that co-administration of the amnion membrane with corticosteroids or propolis yielded positive results in terms of clinical improvement in the defect area. In the study performed by Zheng et al.^[47], conjunctival coverage combined with amnion liquid supernatant eyedrop showed the better therapeutic effect than conjunctival coverage individually. Pessolato et al.^[48] evaluated the amniotic membrane and propolis separately in the reepithelization of second degree dermal burns in rats and reported that both provide beneficial results. In addition, they suggested that they can be used together considering reepithelization and anti-inflammatory effect of amniotic membrane and, debridement and collagen tissue production stimulation and scar formation suppression effect of propolis. Although there was no significant difference between the groups in terms of neovascularization in the present study, it was determined that PRP application was less effective compared to the other treatment methods in terms of corneal thickness and all of AMN groups yielded more successful results.

In conclusion, the amniotic membrane when applied with other treatment methods was successful in the treatment of subacute alkaline burns of the cornea; especially when combined with propolis, faster regression of the defect area was determined. Local application of only propolis were not found very effective. When these data are evaluated, it is thought that the amniotic membrane application in combination with propolis can be improved by planning further studies.

Declaration of Conflicting Interest

The authors declare no financial or other conflicts related to this report.

REFERENCES

1. Ledbetter EC, Gilger BC: Diseases and Surgery of the Canine Cornea and Sclera, **In**, Gelatt KN, Gilger BC, Kern TJ (Eds): Veterinary Ophthalmology, 5th ed., 976-1060, Wiley-Blackwell, USA, 2013.

2. Knollinger AM, McDonald JE, Carpenter NA, Crook EK: Use of equine amniotic membrane free-island grafts for treatment of a midstromal corneal ulcer and descemetocele in a snow leopard (*Panthera uncia*). J Am Vet Med Assoc, 253, 1623-1629, 2018. DOI: 10.2460/javma.253.12.1623

3. Barachetti L, Giudice C, Mortellaro CM: Amniotic membrane transplantation for the treatment of feline corneal sequestrum: Pilot study. *Vet Ophthalmol*, 13, 326-330, 2010. DOI: 10.1111/j.1463-5224.2010.00821.x

4. Chow DWY, Westermeyer HD: Retrospective evaluation of corneal reconstruction using ACell Vet[™] alone in dogs and cats: 82 cases. *Vet Ophthalmol*, 19, 357-366, 2016. DOI: 10.1111/vop.12294

5. Jirsova K, Jones GLA: Amniotic membrane in ophthalmology: Properties, preparation, storage and indications for grafting-a review. *Cell Tissue Bank*, 18, 193-204, 2017. DOI: 10.1007/s10561-017-9618-5

6. Niknejad H, Peirovi H, Jorjani M, Ahmadiani A, Ghanavi J, Seifalian AM: Properties of the amniotic membrane for potential use in tissue engineering. *Eur Cell Mater*, 15, 88-99, 2008.

7. Kim JS, Kim JC, Na BK, Jeong JM, Song CY: Amniotic membrane patching promotes healing and inhibits proteinase activity on wound healing following acute corneal alkali burn. *Exp Eye Res*, 70, 329-337, 2000. DOI: 10.1006/exer.1999.0794

8. Westekemper H, Figueiredo FC, Siah WF, Wagner N, Steuhl KP, Meller D: Clinical outcomes of amniotic membrane transplantation in the management of acute ocular chemical injury. *Br J Ophthalmol*, 101, 103-107, 2017. DOI: 10.1136/bjophthalmol-2015-308037

9. Bouchard CS, John T: Amniotic membrane transplantation in the management of severe ocular surface disease: Indications and outcomes. *Ocul Surf*, 2, 201-211, 2004. DOI: 10.1016/S1542-0124(12)70062-9

10. Deihim T, Yazdanpanah G, Niknejad H: Different light transmittance of placental and reflected regions of human amniotic membrane that could be crucial for corneal tissue engineering. *Cornea*, 35, 997-1003, 2016. DOI: 10.1097/ICO.00000000000867

11. Cavendish RL, de Souza Santos J, Neto RB, Paixão AO, Oliveira JV, de Araujo ED, Silvia AAB, Thomazzi SM, Cardoso JC, Gomes, MZ: Antinociceptive and anti-inflammatory effects of Brazilian red propolis extract and formononetin in rodents. *J Ethnopharmacol*, 173, 127-133, 2015. DOI: 10.1016/j.jep.2015.07.022

12. Castaldo S, Capasso F: Propolis, an old remedy used in modern medicine. *Fitoterapia*, 73 (Suppl. 1): S1-S6, 2002. DOI: 10.1016/S0367-326X(02)00185-5

13. Baki ME, Özcan M, Kerimoğlu G: Oral propolis treatment decelerates experimentally induced osteoarthritis in rats. J Clin Exp Med, 34, 191-194, 2017.

14. Öztürk F, Kurt E, Cerçi M, Emiroglu L, İnan Ü, Türker M, Ilker, S: The effect of propolis extract in experimental chemical corneal injury. *Ophthalmic Res*, 32, 13-18, 2000. DOI: 10.1159/000055581

15. Sá-Nunes A, Faccicoli LH, Sforcin JM: Propolis: Lymphocyte proliferation and IFN-γ production. *J Ethnopharmacol*, 87, 93-97, 2003. DOI: 10.1016/S0378-8741(03)00121-1

16. Kumazawa S, Hamasaka T, Nakayama T: Antioxidant activity of propolis of various geographic origins. *Food Chem*, 84, 329-339, 2004. DOI: 10.1016/S0308-8146(03)00216-4

17. Keshavarz M, Mostafaie A, Mansouri K, Shakiba Y, Motlagh HRM: Inhibition of corneal neovascularization with propolis extract. *Arch Med Res,* 40, 59-61, 2009. DOI: 10.1016/j.arcmed.2008.10.004

18. Lee HS, Lee JH, Kim CE, Yang JW: Anti-neovascular effect of chondrocyte-derived extracellular matrix on corneal alkaline burns in rabbits. *Graefes Arch Clin Exp Ophthalmol*, 252, 951-961, 2014. DOI: 10.1007/s00417-014-2633-3

19. Hansen PA, Guandalini A: A retrospective study of thirty cases of frozen lamellar corneal graft in dogs and cats. *Vet Ophthalmol*, 2, 233-241, 1999. DOI: 10.1046/j.1463-5224.1999.00084.x

20. Kim JC, Tseng SCG: The effects on inhibition of corneal neovascularization after human amniotic membrane transplantation in severely damaged rabbit corneas. *Korean J Ophthalmol* 9, 32-46, 1995.

21. Rootman DB, Trope GE, Rootman DS: Glaucoma aqueous drainage device erosion repair with buccal mucous membrane grafts. *J Glaucoma*, 18, 618-622, 2009. DOI: 10.1097/IJG.0b013e318193c472

22. Ziai S, Rootman DS, Slomovic AR, Chan CC: Oral buccal mucous membrane allograft with a corneal lamellar graft for the repair of Boston type 1 keratoprosthesis stromal melts. *Cornea*, 32, 1516-1519, 2013. DOI: 10.1097/ICO.0b013e3182a480f5

23. Kim JH, Chun YS, Lee SH, Mun SK, Jung HS, Lee SH, Son Y, Kim JC: Ocular surface reconstruction with autologous nasal mucosa in cicatricial ocular surface disease. *Am J Ophthalmol*, 149, 45-53, 2010. DOI: 10.1016/j. ajo.2009.07.030

24. Andrade AL, Laus JL, Figueiredo F, Batista CM: The use of preserved equine renal capsule to repair lamellar corneal lesions in normal dogs. *Vet Ophthalmol*, 2, 79-82, 1999. DOI: 10.1046/j.1463-5224.1999.00052.x

25. Liu J, Sheha H, Fu Y, Liang L, Tseng SC: Update on amniotic

membrane transplantation. *Expert Rev Ophthalmol*, 5, 645-661, 2010. DOI: 10.1586/eop.10.63

26. Küçükerdönmez C, Akova YA, Altinors DD: Vascularization is more delayed in amniotic membrane graft than conjunctival autograft after pterygium excision. *Am J Ophthalmol*, 143, 245-249, 2007. DOI: 10.1016/j. ajo.2006.10.032

27. Wichayacoop T, Briksawan P, Tuntivanich P, Yibchok-anun S: Anti-inflammatory effects of topical supernatant from human amniotic membrane cell culture on canine deep corneal ulcer after human amniotic membrane transplantation. *Vet Ophthalmol*, 12, 28-35, 2009. DOI: 10.1111/j.1463-5224.2009.00670.x

28. Lassaline ME, Brooks DE, Ollivier FJ, Komaromy AM, Kallberg ME, Gelatt KN: Equine amniotic membrane transplantation for corneal ulceration and keratomalacia in three horses. *Vet Ophthalmol*, 8, 311-317, 2005. DOI: 10.1111/j.1463-5224.2005.00405.x

29. Choi US, Labelle P, Kim S, Kim J, Cha J, Lee KC, Lee HB, Kim NS, Kim MS: Successful treatment of an unusually large corneal epithelial inclusion cyst using equine amniotic membrane in a dog. *Vet Ophthalmol*, 13, 122-125, 2010. DOI: 10.1111/j.1463-5224.2010.00765.x

30. Park JH, Jeoung JW, Wee WR, Lee JH, Kim MK, Lee JL: Clinical efficacy of amniotic membrane transplantation in the treatment of various ocular surface diseases. *Cont Lens Anterior Eye*, 31, 73-80, 2008. DOI: 10.1016/j.clae.2007.11.004

31. Takaoka M, Nakamura T, Sugai H, Bentley AJ, Nakajima N, Fullwood NJ, Yokoi N, Hyon SH, Kinoshita S: Sutureless amniotic membrane transplantation for ocular surface reconstruction with a chemically defined bioadhesive. *Biomaterials*, 29, 2923-2931, 2008. DOI: 10.1016/j.biomaterials.2008.03.027

32. Westekemper H, Figueiredo FC, Siah WF, Wagner N, Steuhl KP, Meller D: Clinical outcomes of amniotic membrane transplantation in the management of acute ocular chemical injury. *Br J Ophthalmol*, 101, 103-107, 2017. DOI: 10.1136/bjophthalmol-2015-308037

33. Subasi S, Altintas O, Yardimoglu M, Yazir Y, Karaman S, Rencber SF, Kavram K: Comparison of collagen cross-linking and amniotic membrane transplantation in an experimental alkali burn rabbit model. *Cornea*, 36, 1106-1115, 2017. DOI: 10.1097/ICO.00000000001276

34. Eslani M, Baradaran-Rafii A, Cheung AY, Kurji KH, Hasani H, Djalilian AR, Holland EJ: Amniotic membrane transplantation in acute severe ocular chemical injury: A randomized clinical trial. *Am J Ophthalmol*, 199, 209-215, 2019 DOI: 10.1016/j.ajo.2018.11.001

35. Gheorghe A, Pop M, Burcea M, Serban M: New clinical application of amniotic membrane transplant for ocular surface disease. *J Med Life*, 9, 177-179, 2016.

36. Sharma N, Singh D, Maharana PK, Kriplani A, Velpandian T, Pandey RM, Vajpayee RB: Comparison of amniotic membrane transplantation and umbilical cord serum in acute ocular chemical burns: A randomized

controlled trial. Am J Ophthalmol, 168, 157-163, 2016. DOI: 10.1016/j. ajo.2016.05.010

37. Glass LRD, Freitag SK: Orbital inflammation: Corticosteroids first. *Surv Ophthalmol*, 61, 670-673, 2016. DOI: 10.1016/j.survophthal.2016.01.005

38. Chen HJ, Pires RTF, Tseng SCG: Amniotic membrane transplantation for severe neurotrophic corneal ulcers. *Br J Ophthalmol*, 84, 826-833, 2000. DOI: 10.1136/bjo.84.8.826

39. Baradaran-Rafii A, Eslani M, Haq Z, Shirzadeh E, Huvard MJ, Djalilian AR: Current and upcoming therapies for ocular surface chemical injuries. *Ocul Surf*, 15, 48-64, 2017. DOI: 10.1016/j.jtos.2016.09.002

40. Hepsen IF, Er H, Cekiç O: Topically applied water extract of propolis to suppress corneal neovascularization in rabbits. *Ophthalmic Res*, 31, 426-431, 1999. DOI: 10.1159/000055567

41. Totan Y, Aydin E, Cekiç O, Cihan Daglioglu M, Borazan M, Daglioglu K, Gültek A: Effect of caffeic acid phenethyl ester on corneal neovascularization in rats. *Curr Eye Res*, 23, 291-297, 2001. DOI: 10.1076/ ceyr.23.4.291.5453

42. Clare G, Suleman H, Bunce D, Dua H: Amniotic membrane transplantation for acute ocular burns. *Cochrane Database Syst Rev*, 9, 1-41, 2012.

43. Yang LL, Zhou QJ, Wang Y, Gao Y, Wang YQ: Comparison of the therapeutic effects of extracts from *Spirulina platensis* and amniotic membrane on inflammation-associated corneal neovascularization. *Int J Ophthalmol*, 5, 32-37, 2012.

44. Hopkinson A, McIntosh RS, Tighe PJ, James DK, Dua HS: Amniotic membrane for ocular surface reconstruction: Donor variations and the effect of handling on TFG- β content. *Invest Ophthalmol Vis Sci*, 47, 4316-4322, 2006. DOI: 10.1167/iovs.05-1415

45. Tamhane A, Vajpayee BB, Biswas NR, Pandey RM, Sharma N, Titiyal JS, Tandon R: Evaluation of amniotic membrane transplantation as an adjunct to medical therapy as compared with medical therapy alone in acute ocular burns. *Ophthalmology*, 112, 1963-1969, 2005. DOI: 10.1016/j. ophtha.2005.05.022

46. Lee HS, Lee JH, Kim CE, Yang JW: Anti-neovascular effect of chondrocyte-derived extracellular matrix on corneal alkaline burns in rabbits. *Graefes Arch Clin Exp Ophthalmol*, 252, 951-961, 2014. DOI: 10.1007/s00417-014-2633-3

47. Zheng J, Wei R, Zhang J, Wang Z, Zhu T, Ruan H, Song J: The efficacy of conjunctiva coverage in combination with amnion liquid supernatant eye drop on deep layer corneal ulcer in canine caused by alkali burn combined with mechanical injury. *Kafkas Univ Vet Fak Derg*, 25 (3): 365-372, 2019. DOI: 10.9775/kvfd.2018.21007

48. Pessolato AGT, dos S antos Martins D, Ambrósio CE, Mançanares CAF, de Carvalho AF: Propolis and amnion reepithelialise seconddegree burns in rats. *Burns*, 37, 1192-1201, 2011. DOI: 10.1016/j.burns. 2011.05.016