

Treatment of Complete Urethral Obstruction by using Pneumatic Lithotripsy in a Dog: A Preliminary Report ^[1,2]

Mehmet MADEN ¹   Merve İDER ¹ Kurtuluş PARLAK ² Ahmet ÖZTÜRK ³

^[1] Presented at 11th Veterinary Internal Medicine Congress (Samsun, Turkey, 21-24 May 2015) as an oral presentation

^[2] Presented at 32nd World Veterinary Congress (Istanbul on September 13-17, 2015) as a poster presentation

¹ Selcuk University, Faculty of Veterinary Medicine, Department of Internal Medicine, TR-42079 Konya - TURKEY

² Selcuk University, Faculty of Veterinary Medicine, Department of Surgery, TR-42079 Konya - TURKEY

³ Necmettin Erbakan University, Faculty of Medicine, Department of Urology, TR-42080 Konya - TURKEY

Article Code: KVFD-2015-14298 Received: 26.08.2015 Accepted: 29.09.2015 Published Online: 29.09.2015

Abstract

In this preliminary case presentation, use of the minimally invasive cystoscopic pneumatic lithotripsy technique in the treatment of complete urethral obstruction in a dog has been described. The animal of the case comprised a 5-year old Chihuahua presenting with difficulty during urination and inability to urinate for the previous 2 days. Post-renal azotemia and hematuria was determined. Urethral stones causing complete urethral obstruction were visualized via cystoscopy, fragmented with a pneumatic lithotripter and the stone fragments were removed using the voiding urohydropulsion method. In conclusion, the pneumatic lithotripsy method was successfully used in the treatment of complete urethral obstruction.

Keywords: *Pneumatic lithotripsy, Urethroscopy, Urethral stone, Obstruction, Dog*

Bir Köpekte Tam Üretral Obstrüksiyonun Pnömatik Litotripsisi İle Tedavisi: İlk Rapor

Özet

Bu olgu sunumunda bir köpekte tam üretral obstrüksiyonun tedavisinde minimal invaziv sistoskopik pnömatik litotripsisi tekniğinin kullanımı anlatıldı. Olgunun hayvan materyalini idrar yaparken zorlanma ve son iki gündür idrar yapamama şikâyetleri ile getirilen, postrenal azotemia ve hematuria tespit edilen Chihuahua ırkı, 5 yaşlı bir köpek oluşturdu. Tam üretral obstrüksiyona neden olan üretral taşlar sistoskopi ile görüntülendi, pnömatik litotriptör kullanılarak parçalandı ve taş fragmanları voiding urohydropulsiyon yöntemiyle dışarıya alındı. Sonuç olarak, pnömatik litotripsisi yöntemi tam üretral obstrüksiyonun tedavisinde başarılı bir şekilde kullanıldı.

Anahtar sözcükler: *Pnömatik litotripsisi, Üretroskopi, Üretral taş, Obstrüksiyon, Köpek*

INTRODUCTION

Lithotripsy derives from the Greek words "lith" stone and "tripsis" to break and is a procedure literally meaning "breaking stones". It was first used to fragment kidney stones in humans at Munich University on 7th February 1980. This technique was named "Extracorporeal Shock Wave Lithotripsy" (ESWL). ESWL was followed by the development of intracorporeal techniques administered directly onto the stone using endoscopic methods. Fragmenting of bladder stones became easier with the development of lithotripters applied directly onto the surface of the stone guided by a cystoscope. The

electrohydrolic, ultrasonic, pneumatic and Holmium-YAG laser lithotripsy techniques are widely used in this field ^[1].

Pneumatic lithotripsy (PL) was developed in the 1990s. The method utilizes a rigid energy probe placed directly onto the stone and the stone is then broken into fragments by a drill-like effect due to the energy of the compressed air. The PL method provides a practical and low cost treatment approach in urethral stones due to its reusable probe ^[2]. Pneumatic lithotripsy is used extensively in human medicine ^[3-5]. In veterinary medicine, it was first demonstrated in fragmenting stones placed in the ureters of dogs and pigs in an experimental study ^[6].



İletişim (Correspondence)



+90 332 2233596



mmaden@selcuk.edu.tr

In this case report, the use of a pneumatic lithotripter under the guidance of a rigid cystoscope in the treatment of total urethral obstruction in a 5-year old Chihuahua dog has been described.

CASE HISTORY

The case was a 5-year old Chihuahua, brought to the Small Animal Hospital of Veterinary Faculty, Selçuk University. The case presented difficulty in urination (dysuria, stranguria), inappetence, lethargy and inability to urinate for the previous 2 days. Physical examination of the dog revealed normal body temperature, heart rate and respiratory rate. Distension and pain in the caudal abdomen along with a full urinary bladder were determined upon abdominal palpation. The dog frequently exhibited urination position but was unable to urinate. A full bladder was observed on direct radiographs with no other abnormalities detected. On ultrasound examination, structures presenting acoustic shadows were identified in the bladder and proximally to the os penis. The urethral catheterization attempt after decompressive cystocentesis was unsuccessful. Therefore, it was decided to perform cystoscopy in the dog. The patient's haematological, venous blood gases, serum biochemistry and urine analysis data are shown in *Table 1*. Haematology and venous blood gas data was within the normal range, however, post-renal azotaemia and haematuria was determined. Prior to cystoscopy, the patient was anaesthetized with xylazine (Rompun® Bayer, 2 mg/kg, IM) and ketamine (Ketasol® Interhas, 10 mg/kg, IM). On rigid cystoscopic examination, 2 yellow and rough-surfaced stones proximal to the os penis were seen to have completely obstructed the urethra (*Fig. 2*). The stones were fragmented using a pneumatic

lithotripter (*Fig. 1*) and the urethra was unblocked. The bladder was then entered and stones in the bladder were fragmented. The stone fragments were removed via urination using the voiding urohydropulsion method (*Fig. 3*)^[7-9]. The voiding urohydropulsion method was repeated 3 times.

DISCUSSION

In this preliminary case report, use of minimally invasive cystoscopic pneumatic lithotripsy method in the treatment



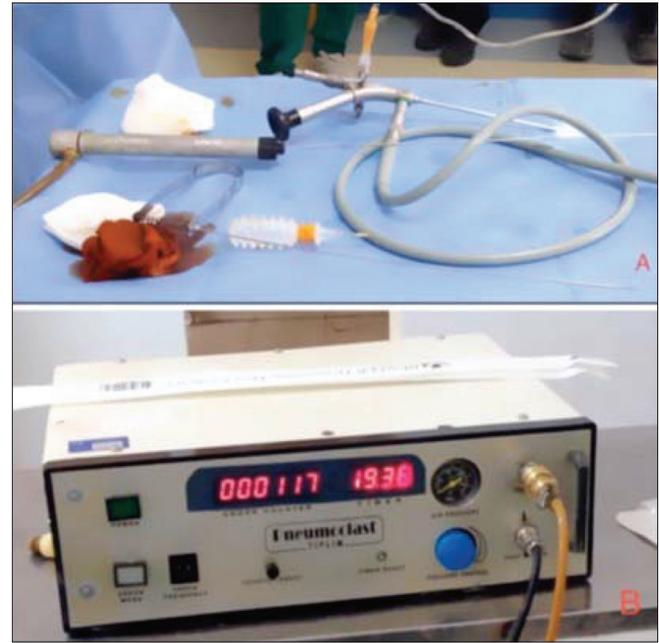

Fig 1. Pneumatic lithotripter and rigid endoscope (A), lithotripter unit (B)
Şekil 1. Pnömatik litotriptör ve rigid endoskop (A), litotriptör ünitesi (B)

Table 1. Laboratory results

Tablo 1. Laboratuvar sonuçlar

Haematology		Blood Gases (Venous)		Serum Biochemistry		Urinalysis	
WBC (m/mm ³)	12.67	pH	7.34	BUN (mg/dl)	57	Colour	Yellow
Lymphocyte (%)	52.5	pCO ₂ (mmHg)	37	Creatinine (mg/dl)	2.3	Appearance	Transparency
Monocyte (%)	21.9	pO ₂ (mmHg)	37	GGT (IU/L)	11.0	SpG	1.020
Granulocyte (%)	25.6	Na ⁺ (mmol/L)	152	ALT (IU/L)	70	pH	6.0
Lymphocyte (m/mm ³)	6.65	K ⁺ (mmol/L)	3.3	ALP (IU/L)	18	Protein	+1
Monocyte (m/mm ³)	2.77	Ca ⁺⁺ (mmol/L)	0.61	Calcium (mg/dl)	8.8	Glucose	-
Granulocyte (m/mm ³)	3.25	Glucose (mg/dl)	122	Phosphorus (mg/dl)	6.8	Keton	-
RBC (M/mm ³)	8.99	Lactate (mmol/L)	3.3	Cholesterol (mg/dl)	237	Bilirubin	-
MCV (fl)	46.7	HCO ₃ ⁻ (mmol/L)	20.0	Triglyceride (mg/dl)	127	Blood	-/+ intact
PCV (%)	41.9	TCO ₂ (mmol/L)	21.1	Total Protein (g/dl)	6.1	Nitrite	-
MCH pg	17.2	BEecf (mmol/L)	- 5.8	Albumin (g/dl)	4.0	RBC/HPF	++ moderate
MCHC (g/dl)	36.9	BE(B) (mmol/L)	- 5.2	Glucose (mg/dl)	215	WBC/HPF	-
RDW	12.1	SO ₂ c (mmol/L)	66	T. Bilirubin (mg/dl)	1.8	Casts/HPF	-
Haemoglobin (g/dl)	15.5	THbc (g/dl)	14.6			Bacteria	-
Trombocyte (m/mm ³)	159					Crystal	-



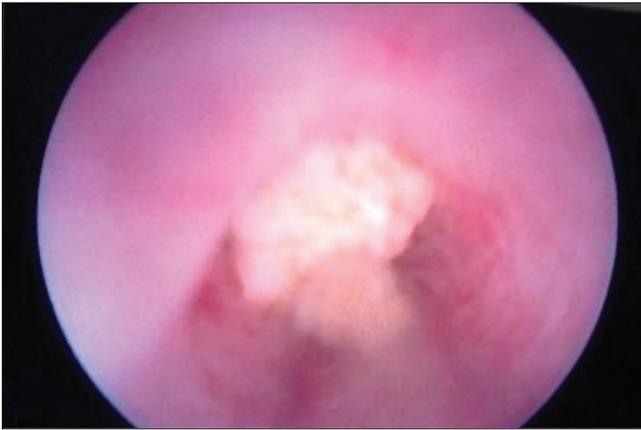

Fig 2. Endoscopic appearance of urethral stones
Şekil 2. Üretral taşların endoskopik görünümü

of complete urethral obstruction caused by stones was described in a dog. The obstruction was successfully resolved and no complications were encountered.

The movement of stones from bladder into urethra is among the most frequent causes of urinary obstruction in dogs. Small breeds are more affected [10]. The urethral obstruction is most commonly reported in the proximal part of os penis, where the urethral diameter is relatively narrow. Urethral stones can be removed using hydro-pulsion, lithotripsy and basket retrieval methods [9], as well as the surgical options of cystotomy and cystolithotomy [11-14]. In this case report, no stones could be visualized on radiographic examination but ultrasonographic examination revealed presence of stones in the bladder and acoustic shadows. In the light of the radioluscent stones present in the bladder and urethra, as well as the acidic nature of the urine pH, it was estimated that this could be either cysteine or urate [15]. Stone analysis could not be performed. The urethral obstruction determined to be located proximally to os penis was cleared using cystoscope-guided pneumatic lithotripsy [3-5] and voiding urohydropulsion [7-9].

Electrohydrolic (ELH) and Ho : YAG (holmium : yttrium, aluminium, garnett) laser lithotripsy methods are used to fragment stones in the urinary system [10,16-20]. ELH is recommended as a minimally invasive method in fragmenting urethral stones in males and bladder stones in females [18]. Endoscopic laser techniques remain limited in dogs weighing less than 6-8 kg and, in particular, due to the restriction of distensibility in the ventral groove of os penis [10,19]. This method has been reported to have advantageous in avoiding urethral mucosa damage [21], however, studies have also reported complications such as haematuria [19,20], superficial mucosal damage [21,22] and secondary stenosis resulting from thermal damage [6] caused by electrohydrolic/ultrasonic probes. High cost of the equipment and the need for technical experience is also among limiting factors [12].

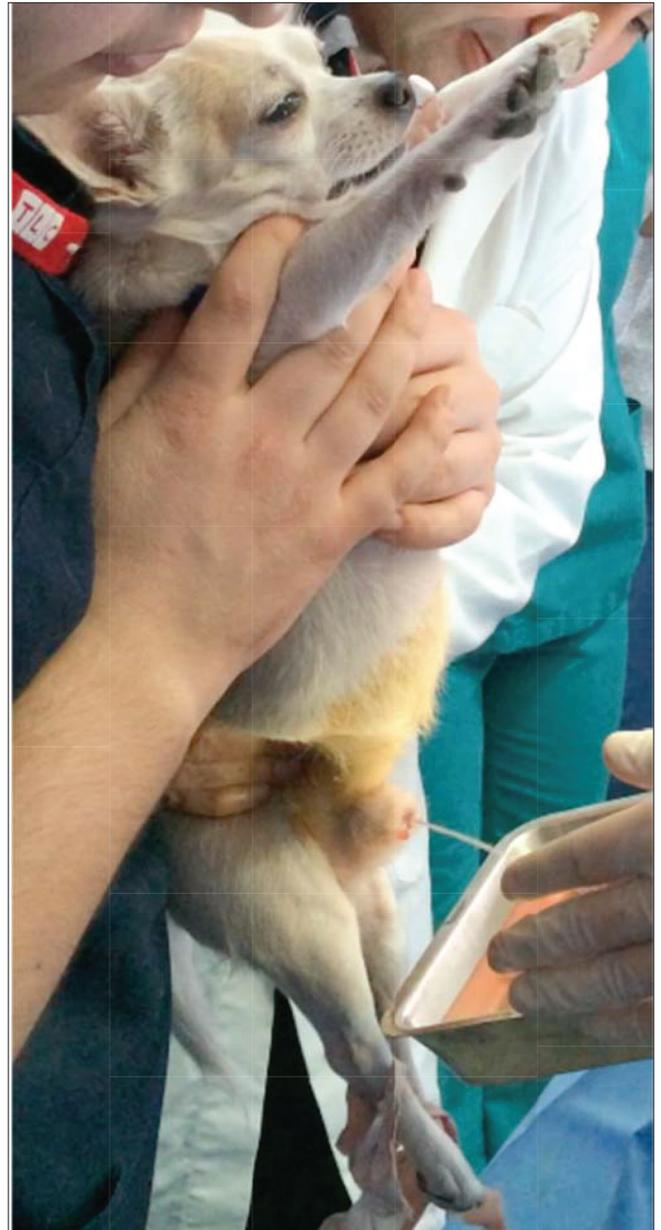

Fig 3. The application of voiding urohydropulsion
Şekil 3. Voiding urohydropulsion uygulaması

Major perioperative complications in the laser lithotripsy are death, urethra or bladder perforation and urethral obstruction; while minor perioperative complications are haematuria, leukocyturia and infection of the urinary system [20]. In studies where Ho : YAG laser lithotripsy was used, haematuria was seen in 18 of 25 dogs during the procedure and in 9 dogs after the procedure [19]. In another study, immediately after lithotripsy, focal lesions, erosions, hemorrhage and ulceration were seen in 4 of 19 dogs. These lesions were formed mostly due to the effect of the stone and tissue damage originating from laser had only developed in 1 case [21]. In another laser lithotripsy procedure performed under the guidance of a cystoscope, complication rates were found to be 17.9% and 13.3% in females and males, respectively [10].

Pneumatic lithotripsy is recommended as a useful, effective and low cost method in the removal of ureter stones in human medicine [3-5,23]. In this case report, urethral stones causing complete urethral obstruction and stones in the bladder were visualized via cystoscopy, fragmented with a pneumatic lithotripter and stone fragment were removed using the voiding urohydropropulsion method (Fig. 3). The pneumatic lithotripsy technique was successfully performed under the guidance of a 3-mm rigid endoscope in a relatively small dog of 3.4 kg/BW and this technique was tolerated well by the dog. Compared to other lithotripsy methods [10,17-19], no complication other than minimal mucosal bleeding observed during fragmenting the urethral stone was seen after the procedure. Protective antibiotics (Baytril® Bayer, 5 mg/kg/daily, PO) were prescribed following the procedure.

In conclusion, the pneumatic lithotripsy method was successfully used in the treatment of complete urethral obstruction. As the pneumatic lithotripsy method was a useful, low-cost, practical and minimally invasive technique in the fragmenting of urethral and bladder stones, authors suggest that based on its use in human medicine, the pneumatic lithotripsy method coupled with a flexible cystoscope may be of help in treating ureter and bladder stone. However further clinical studies are needed for this purpose.

CONFLICT OF INTEREST

Authors disclose no conflict of interest.

REFERENCES

- Lulich JP, Adams LG, Osborne CA:** Lithotripsy. In, Elliott J, Gregory F, Grauer GF (Eds): BSAVA Manual of Canine and Feline Nephrology and Urology. 2nd ed., 198-203, BSAVA, 2007.
- Miller J, Stoller ML:** Intracorporeal lithotripsy: Electrohydraulic, pneumatic, and ultrasonic. In, Manoj Monga M (Ed): Ureteroscopy - Indications, Instrumentation & Technique. 149-160, Springer Science Business Media, New York, 2013.
- Hofbauer J, Hobarth K, Marberger M:** Electrohydraulic versus pneumatic disintegration in the treatment of ureteral stones: A randomized, prospective trial. *J Urol*, 153, 623-625, 1995. DOI: 10.1016/S0022-5347(01)67667-5
- Atar M, Bodakci MN, Sancaktutar AA, Penbegul N, Soylemez H, Bozkurt Y, Hatipoglu NK, Cakmakci S:** Comparison of pneumatic and laser lithotripsy in the treatment of pediatric ureteral stones. *J Pediatr Urol*, 9, 308-312, 2013. DOI: 10.1016/j.jpuro.2012.03.004
- Degirmenci T, Gunlusoy B, Kozacioglu Z, Arslan M, Koras O, Arslan B, Minareci S:** Comparison of Ho:YAG laser and pneumatic lithotripsy in the treatment of impacted ureteral stones: An analysis of risk factors. *Kaohsiung J Med Sci*, 30, 153-158, 2014. DOI: 10.1016/j.kjms.2013.08.007
- Grasso M, Loisides P, Beagler M, Bagley D:** Treatment of urinary calculi in a porcine and canine model using the browne pneumatic impactor. *Urology*, 44, 937-941, 1994. DOI: 10.1016/S0090-4295(94)80190-8
- Lulich JP, Osborne CA:** Management of urocystoliths by voiding urohydropropulsion. *Vet Clin North Am: Small Anim Pract*, 26, 629-637, 1996. DOI: 10.1016/S0195-5616(96)50088-4
- Lulich JP, Osborne CA, Sanderson SL, Ulrich LK, Koehler LA, Bird KA, Swanson LL:** Voiding urohydropropulsion lessons from 5 years of experience. *Vet Clin North Am: Small Anim Pract*, 29, 283-291, 1999. DOI: 10.1016/S0195-5616(99)50016-8
- Osborne CA, Lulich JP, Polzin DJ:** Canine retrograde urohydroplulsion. Lessons from 25 years of experience. *Vet Clin North Am: Small Anim Pract*, 29, 267-281, 1999. DOI: 10.1016/S0195-5616(99)50015-6
- Adams LG, Berent AC, Moore GE, Bagley DH:** Use of laser lithotripsy for fragmentation of uroliths in dogs: 73 cases (2005-2006). *J Am Vet Med Assoc*, 232, 1680-1687, 2008. DOI: 10.2460/javma.232.11.1680
- Grant DC, Harper TAM, Were SR:** Frequency of incomplete urolith removal, complications, and diagnostic imaging following cystotomy for removal of uroliths from the lower urinary tract in dogs: 128 cases (1994-2006). *J Am Vet Med Assoc*, 236, 763-766, 2010. DOI: 10.2460/javma.236.7.763
- Libermann SV, Doran IC, Bille CR, Bomassi EG, Rattezz EP:** Extraction of urethral calculi by transabdominal cystoscopy and urethroscopy in nine dogs. *J Small Anim Pract*, 52, 190-194, 2011. DOI: 10.1111/j.1748-5827.2011.01045.x
- Runge JJ, Berent AC, Mayhew PD, Weisse C:** Transvesicular percutaneous cystolithotomy for the retrieval of cystic and urethral calculi in dogs and cats: 27 cases (2006-2008). *J Am Vet Med Assoc*, 239, 344-349, 2011. DOI: 10.2460/javma.239.3.344
- Jattennavar PS, Kalmath GP:** Urethral obstruction by urinary calculi in a pomeranian dog. *Indian J Anim Res*, 46(1), 100-102, 2012.
- Lulich JP:** Accurate and efficient management of canine urolithiasis: Diagnosis to prevention. *1st Seminar of Veterinary Urology*, 18-19 December, Ankara, 2014.
- Fried NM:** New technologies in endourology potential applications of the Erbium:YAG laser in endourology. *J Endourol*, 15 (9): 889-894, 2001.
- Adams LG, Williams Jr JC, McAteer JA, Hatt EK, Lingeman JE, Osborne CA:** *In vitro* evaluation of canine and feline calcium oxalate urolith fragility via shock wave lithotripsy. *Am J Vet Res*, 66, 1651-1654, 2005. DOI: 10.2460/ajvr.2005.66.1651
- Defarges A, Dunn M:** Use of electrohydraulic lithotripsy in 28 dogs with bladder and urethral calculi. *J Vet Intern Med*, 22, 1267-1273, 2008. DOI: 10.1111/j.1939-1676.2008.0193.x
- Grant DC, Were SR, Gevedon ML:** Holmium:YAG laser lithotripsy for urolithiasis in dogs. *J Vet Intern Med*, 22, 534-539, 2008. DOI: 10.1111/j.1939-1676.2008.0083.x
- Lulich JP, Osborne CA, Albasan H, Monga M, Bevan M:** Efficacy and safety of laser lithotripsy in fragmentation of urocystoliths and urethroliths for removal in dogs. *J Am Vet Med Assoc*, 234, 1279-1285, 2009. DOI: 10.2460/javma.234.10.1279
- Davidson EB, Ritchey JW, Higbee RD, Lucroy MD, Bartels KE:** Laser lithotripsy for treatment of canine uroliths. *Vet Surg*, 33, 56-61, 2004. DOI: 10.1111/j.1532-950x.2004.04002.x
- Mustafa M, Pancaroglu K:** Urine cytology to evaluate urinary urothelial damage of shock-wave lithotripsy. *Urol Res*, 39, 223-227, 2011. DOI: 10.1007/s00240-010-0339-5
- Farahat YA, Elbahnsy AEM, Elashry OM:** A randomized prospective controlled study for assessment of different ureteral occlusion devices in prevention of stone migration during pneumatic lithotripsy. *Urology*, 77, 30-35, 2011. DOI: 10.1016/j.urology.2010.05.063