**CASE REPORT** 

16 (6): 1065-1068, 2010 DOI:10.9775/kvfd.2010.1884

# Is It Possible to Treat Equine Papillomatosis with Ivermectin Given Orally?

Öznur ASLAN \* 🥒 Ertan ORUÇ \*\*

- Erciyes University, Faculty of Veterinary Medicine, Department of Internal Medicine, TR-38090 Kayseri -TURKEY
- \*\* Ataturk University, Faculty of Veterinary Medicine, Department of Pathology, TR-25240 Erzurum TURKEY

## Makale Kodu (Article Code): KVFD-2010-1884

## **Summary**

This case report aims to evaluate the effect of ivermectin in the treatment of a horse with papillomatosis. The horse was a 14-month-old mare, with cutaneous papillomatosis diagnosed by clinical and histopahological examinations. The history revealed that papillomas had developed and progressed in the last 2 months. A single shot of ivermectin (Eqvalan paste®, Topkim, Turkey) at a dose of 200 mcg/kg was orally administered to the horse. The horse was observed at  $7^{th}$ ,  $15^{th}$  and  $30^{th}$  days and no other treatment during the recovery period. Papillomas regressed clearly on the  $7^{th}$  day after the administration of ivermectin treatment and regressed nearly 90% on the  $15^{th}$  day and, showed complete remission on the  $30^{th}$  day. The results obtained in this case indicated that ivermectin might be effect in the treatment of equine papillomatosis.

Keywords: Equine, Ivermectin, Papillomatosis

# Ağız Yoluyla Uygulanan İvermektin ile Equine Papillomatozis Tedavi Edilebilir mi?

#### Özet

Bu çalışmada papillomatozis'li bir atta ivermektin tedavisinin etkinliğinin değerlendirilmesi amaçlanmıştır. Bu olguyu, klinik ve histopatolojik muayenede papillomatozis olduğu belirlenen ve anemnezde iki aydır papillomdan şikayetçi olduğu öğrenilen 14 aylık kısrak oluşturdu. Papillomatozisli ata tek doz ivermektin (Eqvalan paste®, Topkim, Türkiye) 200 mcg/kg oral olarak uygulandı. İyileşme periyodu süresince at 7., 15. ve 30. günlerde gözlendi ve bu sürede herhangi bir başka tedavi uygulanmadı. İvermektin uygulandıktan sonraki 7. günde lezyonların gerilemeye başladığı, 15. günde %90' yakın gerileme olduğu, 30. günde ise tamamen iyileştiği görüldü. Sonuç olarak; equine papillomatozis'te ivermektinin etkili olabileceği düşünülmüştür.

Anahtar sözcükler: At, İvermektin, Papillomatozis

#### INTRODUCTION

Cutaneous papillomas are benign proliferative neoplasms with a complex the etiology and pathogenesis. In animals and men, some forms of cutaneous papilloma are caused by papillomaviruses <sup>1-3</sup>. Cutaneous papillomas in horses occur in acquired and congenital forms. Acquired cutaneuos papilloma in horses is a common viral-induced neoplasm similar to viral papilloma in other species. Viral papillomatosis (warts) and ear papilloma (aural plaque) are recognized as two distinct forms <sup>4-6</sup>. Warts are considered the most common tumors in horses between 1 and 3 years of age <sup>5-7</sup>. Various cutaneous sites, as well as lips, noses, ocular and genital mucous membranes are affected <sup>8</sup>. Papillomas can cause problems due to physical location and esthetics <sup>8,9</sup>.

A variety of treatments have been advocated without agreement on the efficacy <sup>10-12</sup>. The variable success and hazards of several attempted therapies (surgery, laser



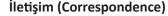



+90 352 3380006/182



oznuratalay@gmail.com

surgery, radiation and topical drugs) have led to an interest in immunotherapy. Stimulation of cell-mediated responses by the injection of immunopotentiators has been somewhat successful <sup>9</sup>.

Ivermectin an anthelmintic, is used commonly in horses for the treatment of parasitism 13,14. Ivermectin may also influence the immune system of the laboratory animals and humans 15-17, but the mechanism involved in immunopotentiating effect of ivermectin is unknown. In general, beneficial effects of the use of ivermectin mediated by the immune system have been observed in Psoroptes cuniculi 18, Dipetalonema viteae 19 and human onchocerciasis infections 20. Immunohistological studies on macrophages in lymph nodes of oncheriasis in human following treatment with ivermectin indicated that young invading macrophages were found within the cellular infiltrate around damaged microflariae and adhering to the microflariae in lymph nodes. It was also reported that the infiltrating macrophages contained increased amounts of the enzymes lysozyme, a-1-anti-chymotrypsin and a-1-antitrypsin <sup>20</sup>. Blakley and Rousseaux <sup>15</sup> showed that antibody production, T lymphocytes and macrophagedependent response were enhanced by ivermectin treatment in mice, therefore the immunomodulating effects of ivermectin may provide an alternative approach for treatment of disease problems involving immunosuppression. Elsewhere, it was shown that serum specific antibody activity increased after ivermectin treatment 18,19. Borku et al.21 reported that ivermectin was effective in the treatment of bovine cutaneous papillomas. However, it appears that no study concerning the use of ivermectin for the treatment of equine papillomatosis has been reported. Thus, we aimed to evaluate the role of ivermectin given orally in therapeutic dose for the treatment of equine papillomatosis.

#### CASE HISTORY

A cross breed, 14 months aged horse in Cappadocia, showing cauliflower-like masses of varying sizes, elevated around the lips and nose (Fig. 1-A) was evaluated this study. These masses were diagnosed as papillomas following clinical and histopathological examination (Fig. 1-D). Anamnesis revealed that these lesions had appeared 2 months ago, diffused around the lips and the nose and resulted in difficulty in feeding and restraining. At the clinical examination were observed small, circumscribed and overflowed cutaneous horny masses from 0.2 to 1.5 cm in diameter on the lower limb and nose regions. About 50-55 masses in number were detected.

A single shot of ivermectin (Eqvalan paste®, Topkim,

Turkey) at the dose of 200 mcg/kg was orally administered to the horse. The horse was observed at 7<sup>th</sup>, 15<sup>th</sup> and 30<sup>th</sup> days and no other treatment during the recovery period.

Skin biopsies containing papillomas were obtained under local anesthesia. Biopsies were fixed in 10% neutral-buffered formalin, embedded in paraffin, sectioned and stained with haematoxylin and eosin (H&E). In histopathological examination, uniform epidermal hyperplasia and expansion of the stratum spinosum were determined. There was parakeratosis and hyperkeratosis in stratum corneum. Acanthosis was seen in stratum spinosum. Stratum spinosum cells were swollen and their cytoplasms contained basophylic granules of various sizes. There were capillary dilatation, hyperemia and lymphocytic infiltration in the propria (Fig. 1-D). Based on the gross and histopathological findings, the case was described as papillomatosis.

Anamnesis revealed that papillomas regressed clearly on the 7<sup>th</sup> day after the administration of ivermectin treatment. The papillomas were observed to regress and decreased about 5-6 masses in number (nearly 90%) on the 15<sup>th</sup> day (*Fig. 1-B*) and showed complete remission on the 30<sup>th</sup> day (*Fig. 1-C*). After the treatment, no recurrence was learned at the anamnesis.

#### DISCUSSION

Papillomas are common cutaneous tumors in animals. Growths are pedunculated with a verrucous (wartlike) to cauliflower-like (smoother) surface <sup>7</sup>. Small swollen keratinized papillomas caused by equine papilloma virus are seen widely around the lips and the nose in horses <sup>9</sup>. In this case, a high number of papillomas in various sizes were found around the mouth and the nose.

Papillomavirus infection is the most common cause of papillomas <sup>7</sup>. Papillomavirus is readily detected in these acquired lesions, and the presence of keratinocytes with nuclear atypia, cytoplasmic vacuolization, and keratohyaline granule abnormalities (koilocytes) is characteristic. Koilocytes occur only within maturing keratinocytes in the superficial or intermediate layers of the epidermis and must be distinguished from keratinocytes with cytoplasmic vacuolar change due to other causes, such as glycogen accumulation <sup>7,22,23</sup>. The presence of changed keratinocytes known as koilocyte in this case suggested that the papilloma was of a viral origin.

There are various modalities in the treatment of papillomas. In animal papillomas, methods used for treatment include surgery, laser surgery, radiation,

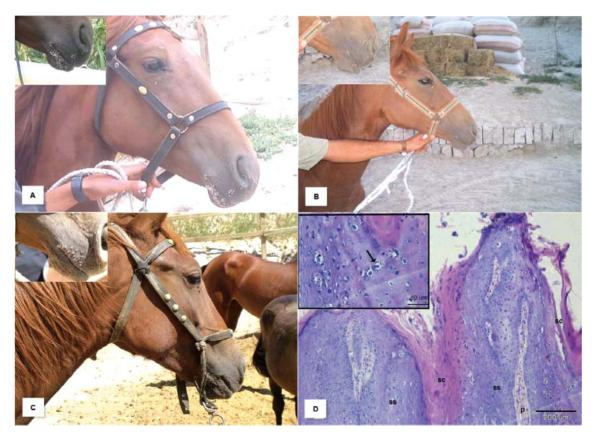

**Fig 1. A-** Horse. Mandibular region. Papilloma. Circumscribed and overflowed cutaneous horny masses. Before ivermectin administration, **B-** Mandibular region. On day 15 after ivermectin administration. Evident healing of the nodules, **C-** Mandibular region. At 30<sup>th</sup> day after ivermectin administration. Evident healing of the nodules, **D-** Papilloma. Epidermal hyperplasia in stratum spinosum (ss), parakeratosis and hyperkeraratosis in stratum corneum (sc) H-E. Insert: stratum spinosum. Basophylic granules of varying sizes in the cytoplasm of swollen epithelial cells. Hyperemia and cellular infiltration in the propria. p: propria

**Şekil 1.** *A-* İvermektin uygulaması öncesi atta ağız bölgesindeki yaygın karnabahar görünümlü kornifiye kitleler, *B*İvermektin uygulamasından sonraki 15. günde atta ağız bölgesindeki iyileşen nodüller, *C-* İvermektin uygulamasından
sonraki 30. günde atta ağız bölgesinde tamamen lezyonların iyileşmesi, *D-* Stratum spinosumda (ss) hiperplazi,
stratum corneum(sc)'da hiperkeratozis ve parakeratozis. Şişmiş olan epitel hücre sitoplazmasında çeşitli boylarda
bazofilik granüller. Propriada (p) hiperemi ve sellüler infiltrasyon

topical drugs etc. Another treatment method is administration of drugs (levamisole etc.) or chemical substances to stimulate the nonspesific immune system <sup>9,23</sup>. It was reported that ivermectin, an anthelmintic drug, increased antibody production, T lymphocyte and macrophage-dependent response, and therefore had an immunomodulator effect 15,18,19. The effects on immune system of ivermectin using in the different species, application routes and doses is variable. Sajid et al.24 was reported that the effect of ivermectin on the macrophages engulfment activity was observable when the drug concentration was 600 μg/kg. However, ivermectin was found no increase in the agglutinating antibody titer against Salmonella antigen in rabbits treated with ivermectin at 200 µg/kg 16 and caused a decrease in ability of lymphocytes to divide in response to mitogens in lambs 25. Borku et al.21 have found that they achieved success with ivermectin given subcutaneously in therapeutic dose for the treatment of bovine cutaneous papillomas. Therefore, in this study was used ivermectin in the therapeutic dose orally for the treatment of equine papillomatosis. We observed that oral ivermectin treatment in the therapeutic dose brought about a rapid recovery in a horse with papilloma. This case report may contribute as an easy-to-use, effective and noninvasive treatment method for the clinician.

In conclusion, it was observed that oral ivermectin administration might be effective in an equine papillomatosis case. We hope that the data generated here may contribute the current knowledge on the treatment strategies of cutaneous papillomatosis in equine.

#### **REFERENCES**

**1. Campo MS:** Animal models of papillomavirus pathogenesis. *Virus Res,* 89, 249-261, 2002.

- **2. Jelinek F, Tachezy R:** Cutaneous papillomatosis in cattle. *J Comp Pathol*, 132, 70-81, 2005.
- **3. Nicholls PK, Stanley MA:** The immunology of animal papillomaviruses. *Vet Immunol Immunopathol,* 73, 101-127, 2000.
- **4. Pascoe RRR, Knottenbelt DC:** Manual of Equine Dermatology. 1st ed., pp. 94-95, WB Saunders, London, 1999.
- **5. Scott DW, Miller WH:** Neoplastic and Non-neoplastic tumors. **In,** Kersey R, LeMelledo D (Eds): Equine Dermatology. pp. 698-793, Saunders, St. Louis, 2003.
- **6. Williams MA:** Papillomatosis: warts and aural plaques. **In,** Robinson NE (Ed): Current Therapy in Equine Medicine. 4th ed., pp. 389-399, WB Saunders, Philadelphia, 1997.
- **7. White KS, Fuji RN, Valentine BA, Bildfell RJ:** Equine congenital papilloma: Pathological findings and results of papillomavirus immunohistochemistry in five cases. *Vet Dermatol*, 15, 240-244, 2004.
- **8. Cook RH, Olson CJr:** Experimental transmission of cutaneous papilloma of the horse. *Am J Pathol*, 27, 1087-1097, 1951.
- **9.** Murphy FA, Gibbs EPJ, Horzinek MC, Studdert MJ: Veterinary Virology. p. 341, Academic Press, London, 1999.
- **10. Or E, Bakırel U:** Kutan papillomatoz. **In,** Gul Y (Ed): Gevis Getiren Hayvanların Ic Hastalıklari (Sıgır, Koyun-Keci). pp. 387-388, Ozkan Matbaacilik Ltd. Sti., Ankara, 2002.
- **11. Cimtay I, Biricik HS, Keskin O, Baba ZF:** Comparative studies on the efficacy of different vaccination methods in the treatment of bovine papillomatosis. *Turk J Vet Anim Sci*, 27, 929-933, 2003.
- **12. Hemmatzadeh F, Fatemi A, Amini F:** Therapeutic effects of fig tree latex on bovine papillomatosis. *J Vet Med B,* 50, 473-476, 2003.
- **13. Courtney CH, Roberson EL:** Avermectin. **In,** Adams HR (Ed): Veterinary Pharmacology and Therapeutics. p. 920, Iowa State University Press, Ames, Iowa, 1995.
- **14. Alabay M:** Veterinary anthelmintics. *Kafkas Univ Vet Fak Derg,* 2, 237-245, 1996.

- **15. Blakley BR, Rousseaux CG:** Effect of ivermectin on the immune response in mice. *Am J Vet Res,* 52, 593-595, 1991.
- **16. Savanur NH, Honnegowda KNV, Shastri KG, Narayana KK:** Effect of ivermectin on immune response in rabbits inoculated with *Salmonella* antigen. *Indian Vet J,* 72, 221-223, 1995.
- **17. Lopez-Olvera JR, Hofle U, Vicente J, Fernandez-De-Mera IG, Gortazar C:** Effects of parasitic helminths and ivermectin treatment on clinical parameters in the European wild boar (Sus scrofa). Parasitol Res, 98, 582-587, 2006.
- **18.** Uhlir J: Effect of ivermectin on the development of serum antibody activity in rabbits infested with *Psoroptes cuniculi* (Acari: Psoroptidae). *Folia Parasitol* (Praha), 38, 79-82, 1991.
- **19. Rao UR, Chandrashekar R, Subrahmanyam D:** Effect of ivermectin on serum dependent cellular interactions to *Dipetalonema viteae* microfilariae. *Trop Med Parasitol*, 38, 123-127, 1987.
- **20.** Knab J, Darge K, Buttner DW: Immunohistological studies on macrophages in lymph nodes of onchocerciasis patients after treatment with ivermectin. *Trop Med Int Health*, 2, 1156-1169, 1997.
- **21.** Borku MK, Atalay O, Kibar M, Cam Y, Atasever A: Ivermectin is an effective treatment for bovine cutaneous papillomatosis. *Res Vet Sci*, 83, 360-363, 2007.
- **22. Rosai J:** Ackerman's Surgical Pathology. 8th. ed. p. 1358, MO: Mobsy- Year Book, St.Louis, 1996.
- **23. Shah KV, Howley PM:** Papillomaviruses. **In,** Fields BN (Ed): Virology. 3th ed., pp. 2077-2109, Lippincott-Raven Publisher, Philadelphia, 1996.
- **24.** Sajid MS, Iqbal Z, Muhammad G, Sandha MA, Kahn MN, Saqib M, Iqbal MU: Effect of ivermectin on the cellular and humeral immune responses of rabbits. *Life Sci*, 80, 1966-1970, 2007
- **25.** Stankiewicz M, Cabaj W, Jonas WE, Moore LG, Millar K, Ng Chie W: Influence of ivermectin on cellular and humoral immune responses of lambs. *Vet Immunol Immunopathol*, 44, 347-358, 1995.