## Echocardiographic, Magnetic Resonance Angiography and Pathologic Results of an Iliac Arterial Thromboembolism (Saddle Thrombus)

in a Cat<sup>[1]</sup>

## (Bir Kedide İliak Arteryal Tromboembolizmin (Saddle Trombus) Ekokardiyografik, Magnetik Rezonans Anjiografi ve Patolojik Bulguları)

Hakan SALCI <sup>1</sup> Meriç KOCATÜRK <sup>2</sup> Volkan İPEK <sup>3</sup> Melike ÇETİN <sup>1</sup> M. Müfit KAHRAMAN <sup>3</sup> Zeki YILMAZ <sup>2</sup>

<sup>[1]</sup> This case has been presented as poster in "15<sup>th</sup> National Congress Veterinary Surgery (1<sup>st</sup> International Turkey Veterinary Surgery Congress), Erzurum, Turkey, 11<sup>th</sup>-14<sup>th</sup> May, 2016"

<sup>1</sup> Department of Surgery, Faculty of Veterinary Medicine, Uludag University, TR-16059 Bursa - TURKEY

<sup>2</sup> Department of Internal Medicine, Faculty of Veterinary Medicine, Uludag University, TR-16059 Bursa - TURKEY

<sup>3</sup> Department of Pathology, Faculty of Veterinary Medicine, Uludag University, TR-16059 Bursa - TURKEY

Article Code: KVFD-2016-16579 Published Online: 05.08.2016

## Dear Editor,

Arterial thromboembolism (ATE) is a common mortal complication of the myocardial diseases in cats <sup>[1-3]</sup>. The different forms of the cardiomyopathy cause the ATE, and underlying cardiac etiology is the hypertrophic cardiomyopathy (HCM) in 13% of encountered cases <sup>[1,2]</sup>. Endothelial dysfunction associated with slowing down of the circulation in left atrium leads to local thrombus formation. Thrombus origins to left atrium and cause the ATE and ischemia at the bifurcation of the distal abdominal aorta, which is named as "saddle thrombus". Diagnosis of the disease usually determined based on the clinical examination results and prognosis is poor, if the ischemia localizes the hind limbs bilaterally <sup>[1,3]</sup>. Here, echocardiographic (ECHO), magnetic resonance angiography (MRA) and pathologic results of an iliac ATE in a cat were presented for veterinary practitioners in a cat.

Scottish fold breed, a 2 year-old, male cat was presented with sudden onset of bilateral hind limb paresis. Clinically, bilateral painfully hind limbs, lack of the femoral pulsation, cyanotic pulvinuses and paraparesis were detected. There was no abnormality on the radiographs of the vertebral column. Electrocardiography pointed out the sinus rhythm; however, ECHO examinations revealed the HCM (*Fig. 1*). These results suspected the ATE; thus, a MRA was planned to investigate the distal branches of the aorta. The MRA images demonstrated that there was a narrowing abdominal aorta at the level of kidneys and the contrast

+90 224 2940841

hsalci@uludag.edu.tr

medium (omnipaque 10 ml, iv.) was not progressing caudally at the level of iliac arteries (*Fig. 2*).

Based on the ECHO and MRA results an ATE (saddle thrombus) due to HCM was diagnosed.

Medically, a therapy protocol including prednisolone (1 mg/kg, iv.), heparin (0.1 ml, iv.), ranitidine (2.2 mg/kg orally) and enalapril (2.5 mg, oral) were started daily, and aspirin (100 mg, orally) was added this protocol after a day. However, the cat died in a week even though the care and therapy regimen provided.

In the necropsy, a "Y" shaped, 3-4 cm long, fragile, heterogenic thrombus was determined at the caudal abdominal aorta, which was extending to bifurcation of the iliac arteries. It was also attached to vessels lumens (*Fig. 3a*).

Microscopically, a fibrin thrombus attached to intima of the vessel was observed (*Fig. 3b*).

## REFERENCES

**1. Koyama H, Matsumoto H, Fukushima R, Hirose H:** Local intra-arterial administration of urokinase in the treatment of a feline distal aortic thromboembolism. *J Vet Med Sci*, 72, 1209-1211, 2010.

**2. Schoeman JP:** Feline distal aortic thromboembolism: A review of 44 cases (1990-1998). *J Feline Med Surg*, 1, 221-231, 1999. DOI: 10.1053/ jfms.1999.0049

**3. Fuentes VL:** Arterial thromboembolism. Risks, realities and a rational first-line approach. *J Feline Med Surg*, 14, 459-470, 2012. DOI: 10.1177/1098612X12451547

**iletişim (Correspondence)** 

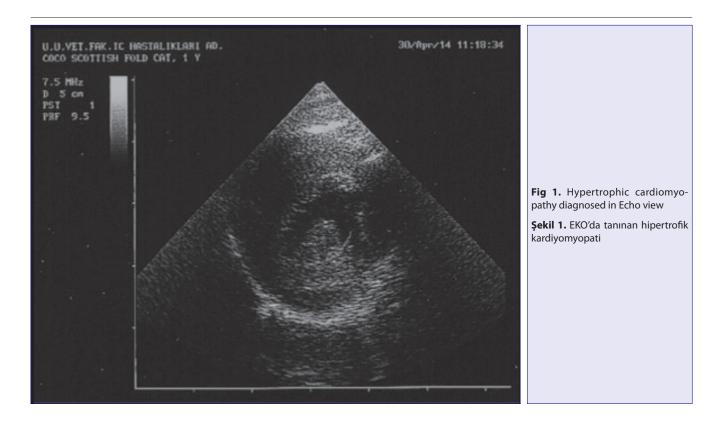

**Fig 2.** MRA view. The point of arterial thromboembolism observed in the abdominal aorta (*arrow*)

**Şekil 2.** MRA görüntüsü. Abdominal aortada görülen arteryal tromboembolizmin bulunduğu nokta (*ok*)

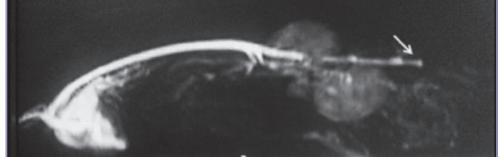

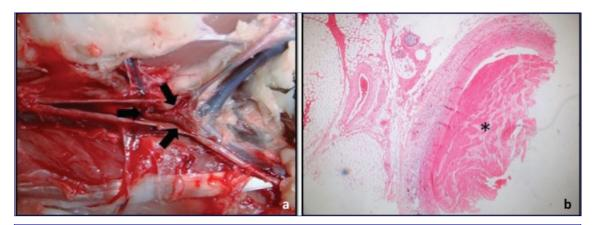

**Fig 3. a-** "Y" shape thrombus determined at the caudal abdominal aorta and bifurcation of the iliac arteries, **b-** a mostly fibrin thrombus attached to intima of the vessel intima (*asterix*), H&E x40

Şekil **3. a-** Caudal abdominal aortada, iliak arterlerin bifurkasyosunda saptanan "Y" biçimindeki trombus (oklar), **b-** çoklukla damar intimasına yapışık fibrin trombusu (*asterisk*), H&E x40