JOURNAL HOME-PAGE: http://vetdergi.kafkas.edu.tr Online Submission: http://vetdergikafkas.org

Investigation of the Effects of N-Acetyl Cysteine and Resveratrol to Acute Phase Response in Rats with Experimentally Induced Arthritis^[1]

Sena CENESIZ * Gulay CIFTCI * M. Yavuz GULBAHAR ** Gul Fatma YARIM * H. Ozlem NISBET *** Yonca KABAK ** Cevat NISBET *

[1] This study was supported by Ondokuz Mayis University Research Fund (BAP-No: Vet-055)

* Department of Biochemistry, Faculty of Veterinary Medicine, University of Ondokuz Mayis, TR-55139 Samsun - TURKEY

** Department of Pathology, Faculty of Veterinary Medicine, University of Ondokuz Mayis, TR-55139 Samsun - TURKEY

*** Department of Surgery, Faculty of Veterinary Medicine, University of Ondokuz Mayis, TR-55139 Samsun - TURKEY

Makale Kodu (Article Code): KVFD-2012-6900

Summary

The aim of the study was to investigate and compare the effects of N-acetyl cysteine (NAC) and resveratrol on acute phase response in rats with experimentally induced arthritis. In this study, 30 Sprague-Dawley mature rats were inoculated with two doses of Freund's Complete Adjuvant (FCA) by means of intradermal injections into the left hind claws of all rats. Rats were divided into three groups at the 15th day of arthritis formation process, 15% ethyl alcohol was applied to group 1 rats via i.p., NAC was applied to group 2 rats via i.p. and resveratrol was applied to group 3 rats via i.p. for 21 days. Following the experimental period, blood was collected from the rats and then they were euthanized, and the joint tissues were collected. No significant differences were found in serum TNF- α , IL-1 β , IL-6 levels and ADA activity and a decrease was determined in MDA levels in the resveratrol group. According to histopathological result, decreases in the loss of cellularity and adhesion were determined as P<0.05 and P<0.01, respectively in group received resveratrol. Compared to arthritis group, the decrease (P<0.05) in safranin-O ortochromatosis in group 2 and 3 was found. However the recovery from synovial inflammation (P<0.01) was determined both in NAC and resveratrol groups. The best recovery rate was recorded in the resveratrol group. In conclusion, resveratrol may be suggested to use in arthritis therapy alternative to NAC.

Keywords: Adjuvant arthritis, N-acetyl cysteine, Resveratrol, Rat

Deneysel Olarak Artrit Oluşturulan Ratlarda N-Asetil Sistein ve Resveratrolün Akut Faz Yanıta Etkisinin Araştırılması

Özet

Çalışmamızda deneysel olarak artrit oluşturulmuş ratlar üzerinde N-asetil sistein (NAS) ve reveratrolün akut faz üzerine etkileri karşılaştırıldı. Araştırmada Sprague-Dawley ırkı 30 adet yetişkin rat kullanıldı. Freund's Complete Adjuvant (FCA) ile tüm ratların sol arka ayak pençelerine, 0.1 ml iki doz (0. ve 7. gün) intradermal injeksiyon uygulandı. Artrit oluşum sürecinin 15. gününde ratlar üç ayrı gruba ayrıldı; grup 1 ratlara %15 etil alkol i.p. grup 2 ratlara NAS i.p., grup 3 ratlara resveratrol i.p. 21 gün boyunca uygulandı. 21 günlük deneme sürecinin sonunda ratlardan kan alındıktan sonra ötanazi yapılarak eklem dokuları alındı. Biyokimyasal parametrelerden serum TNF-α, IL-1β, IL-6 düzeyleri ve ADA aktivitesinde istatistiksel olarak bir değişiklik meydana gelmezken MDA seviyesinde 3. grupta azalma (P<0.05) tespit edildi. Histopatolojik sonuçlarda ise resveratrol verilen gurupta kıkırdak selülarite kaybında P<0.05, adezyonda P<0.01'lik bir azalma görüldü. Safranin-O ile ortokromazisisinde, her iki gruptada (grup2 ve grup3) artrit grubuna göre azalma P<0.05, sinovyal inflamasyonda ise NAS ve resveratrol gruplarının her ikisinde de düzelme P<0.01 kaydedilirken, en iyi düzelmeyi resveratrol grubu oluşturdu. Sonuç olarak artritis tedavisinde NAC'a alternatif olarak resveratrolün önerilebileceği düşünülmektedir.

Anahtar sözcükler: Adjuvan artrit, N-asetil sistein, Resveratrol, Rat

INTRODUCTION

Adjuvant arthritis (AA) is an immunologic response developed against an adjuvant as an antigen. This is used

frequently as a rheumatoid arthritis (RA) model because of the similarity of their histopathologic views and formation

أletişim (Correspondence) ألم

+90 362 3121919

scenesiz@omu.edu.tr

paths (both are results from a cellular immune response) ^{1,2}. Secondary reactions such as inflammatory lesions at the contralateral claw, arthicular zones, nose, ears and tail and changes in body weight and organs such as thymus, spleen may be observed after a 10-12 days of latent period following the application ^{1,3}.

NAC (N- acetyl cysteine), a thiol compound, is a potent antioxidant and anti-inflammatory agent. It is a good glutathione precursor and scavenger free oxygen radicals, hydroxyl radicals and hypochloric acid by its direct effects as the basic reductor ⁴. While redox activate the sensitive exchange factors rapidly, inflammation activates the genes encoding the immune and acute phase response ^{5,6}.

Resveratrol (3,5,4'-*trans*-trihydroxystilbene) is a polyphenol present in grape seed and red vine. It has anti-inflammatory, anticarcinogenic and antioxidative biological activities and prevents lipid peroxidation ^{7,8}.

The aim of this experimental study is to investigate the effects of resveratrol and NAC, on serum TNF- α , IL-1 β , IL-6, ADA and MDA parameters using their anti-inflammatory characteristics, and to determine the histopathologic changes in the articular tissue of AA induced rats.

MATERIAL and METHODS

Animal Material

A total of 30, six-month-old male Sprague-Dawley rats of 20-24 weeks weighting 350-500 g were included in this study. Animal were kept in cages at room temperature (22-25°C) with a 12:12 h light:dark cycle. Rats were provided supplied from Ondokuz Mayis University Medical and Surgical Research Laboratory and were housed at this laboratory during the experimental period. This study was approved by the Ondokuz Mayis University Ethics Committee. Arthritis in rats was induced according to the methods described previously for RA evaluation ^{1,9}. Briefly, two 0.1 ml doses of Freund's Complete Adjuvant (FCA) (which is a suspension of heatkilled Mycobacterium tuberculosis in mineral oil; Sigma Aldrich, USA.) by intradermal injections (at days 0 and 7) were applied using 22 gauge syringe into the left hind paws of all rats. After the two week period, arthritis formation was evaluated and rats were divided into three groups. Group 1 rats (n=10) were inoculated with 15% ethyl alcohol via i.p. route, Group 2 rats (n=10) were inoculated with 100 mg/ kg/day NAC via i.p. (Sigma, Germany) route and Group 3 rats (n=10) were inoculated with 10 mg/kg/day resveratrol solution in 15% ethyl alcohol via i.p. route for 21 days ^{10,11}. Rats were fed ad libitum during whole procedure. Two rats died in Group 2 in the experimental period and procedure was continued with 8 rats in this group. At the end of the period, blood samples were collected and rats were euthanatized under high level ether anaesthesia and articular tissues were sampled for histopathologic examination.

Biochemical Analyses

Serum were obtained from the blood samples and these were assessed for TNF- α , IL-1 β , IL-6 using ELISA test kits (BioSource Int. Inc rat kit, California, USA- plate reader digital and anolog systems Roma, Italy)

ADA activity was determined according to Giusti¹² method. This is the colorimetric method based on the measurement of the formation of ammonia by Berthelot reaction: ammonia which is produced when ADA acts on excess adenosine forms an intensely blue indophenol with sodium hypochloride and phenol in alkaline solution. Sodium nitroprusside is used as the catalyst of the reaction. The ammonia concentration is directly proportional to the absorbance value of the indophenol at wavelength 628 nm (Genesys 10S UV-Vis spectrophotometer). One unit of ADA is defined as the amount of enzyme required to release 1 µmol ammonia per minute from adenosine under standard assay conditions.

Serum MDA levels were determined based on the spectrophotometric measurement of the product generated upon the reaction of MDA with thiobarbituric acid by Yoshioka *et al.*¹³.

Pathologic Examinations

At the end of the experiment, stifle joints of rats were removed and fixed in 10% formaline. Then, they were decalcified in 10% formic acid prepared with 2% paraformaldehyde for 3 weeks. After decalcification procedure, sagittal sections of stifle joints were taken, washed, dehydrated in degreed ethanol, transparented with xylol and finally blocked into paraffin. Five µm sections were taken from the prepared tissue blocks and stained with Haematoxylen-Eosine and Safranin O stains.

Microscopic examinations were performed by comparing the study groups. Changes formed at the joints were evaluated using a scoring system by modifying the system developed by Salter¹⁴. Presence of matrix proteoglycan loss in cartilage was examined with Safranin O staining^{15,16}.

Statistical Analyses

Generated linear model analyses method (GENMOD) was used and executed at the logarithmic scale.

RESULTS

Two intradermal injections of FCA into the left hind paw were resulted in a significant inflammatory reaction in the paw. Following the determination of this formation, in the NAC and resveratrol received groups, a decrease in oedema and local inflammatory reaction symptoms such as regional inflation, heat, pain, function loss was recorded.

Biochemical Results

Serum TNF- α level was 45.0±3.07 pg/ml in the group 1,

44.8 \pm 2.20 pg/ml in group 2 and 42.6 \pm 2.10 pg/ml in group 3. Serum IL-1 β levels in group 1, group 2 and group 3 were 1.70 \pm 2.5 pg/ml, 1.67 \pm 1.9 pg/ml and 1.66 \pm 2.2 pg/ml, respectively. Serum IL-6 levels in group 1, group 2 and group 3 were 53.8 \pm 1.2, 52.2 \pm 2.5 and 50.0 \pm 2.0, respectively (*Table 1*). There were no statistical variations (differences) for all three groups. ADA activities levels were 15.27 \pm 4.6 U/L in group 1, 14.43 \pm 2.5 U/L in group 2 and 12.77 \pm 2.3 U/L in group 3. MDA levels were 11.99 \pm 1.3 µmol/L in group 1, 11.94 \pm 1.6 µmol/L in group 2 and 8.2 \pm 0.4 µmol/L in group 3 (*Table 2*). While no difference was determined between the groups regarding ADA activity, in MDA level, a decrease was found in group 3 and group 1 compared to group 2 (P<0.05).

Table 1. Group 1 serum TNF-α, IL-1β, IL-6 levels Tablo 1. Grup 1 serum TNF-α, IL-1β, IL-6 düzeyleri							
Groups	TNF- α (pg/ml)	IL-1β (pg/ml)	IL-6 (pg/ml)				
11 Group 1 (n=10)	45.0±3.07	1.70±2.5	53.8±1.2				
1 Group 2 (n=8)	44.8±2.20	1.67±1.9	52.2±2.5				
Group 3 (n=10)	42.6±2.10	1.66±2.2	50.0±2.0				

Pathological Results

After staining with safranin O performed to detect proteoglican loss in cartilage, the difference in loss of staining in group 1 was found as statistically important compared to group 1 and group 2 (P<0.05) (*Table 3*). The structural changes (i.e superficial fibrillation, vertical fissure and cartilage erosion) in the joint cartilage were more severe in group 1 than the other groups. Remarkable chondrocyte loss and pannus formation was observed in group 1 and group 2 compared to group 3. While in major cases in groups 1 and 2, widespread lymphocyte infiltration as well as neutrophil

Table 2. Group 2 serum ADA activity and MDA levels Tablo 2. Grup 2 serum se ADA aktivitesi ve MDA düzeyleri						
Groups	ADA (U/L)	MDA (μmol/L)				
11. Group 1 (n=10)	15.27±4.6	11.99±1.3ª				
Group 2 (n=8)	14.43±2.5	11.94±1.6ª				
Group 3 (n=10)	12.77±2.3	8.2±0.4 ^b				
P<0.05						

Table 3. Semiquantitative histopathological analysis results of the rat stifle joints **Table 3.** Grup 1.2.3 rat eklem histopatolojik median ve analiz sonuclari

Tablo 3. Grup 1,2,3 rat eklem histopatolojik median ve analiz sonuçian								
Groups	Safranin-O Orthochromatosis	Matrix Loss	Loss in Chondrocyte Cellularity	Cloning of Chondrocytes	Synovial Inflammation	Adhesions		
Group 1 (n=10)	2.00 ^{a*}	2.00	1.00ª*	0	3.00 ^{a**}	2.00 a**		
Group 2 (n=8)	1.00 ^{b*}	1.50	1.00 ^{a*}	0	2.00 ^{b**}	2.00 a**		
Group 3 (n=10)	1.00 ^{b*}	1.50	0.50 ^{b*}	0	1.00 ^{c**}	1.00 ^{b**}		
* P<0.05 ** P<0.01								

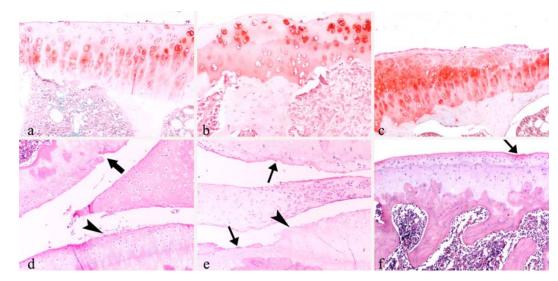

Fig 1. (a-c) Safranin-O, (d-e) Haematoxylene Eosine, (a) Moderate level proteoglycan loss in cartilage, Group 1, x200, (b) Mild level proteoglycan loss in cartilage, Group 2, x200, (c) Mild level proteoglycan loss in cartilage, Group 3, x400, (d) Vertical fissure in cartilage (*thin arrow*) and superficial fibrillation (*arrow head*), Group 1., x200, (e) Severe erosion (*thin arrows*) and superficial fibrillation (*arrow head*) at the cartilage surface, Group 2, x200, (f) Mild erosion at cartilage surface (*thin arrow*), Group 3, x200

Şekil 1. (a-c) Safranin-O, (d-e) Hematoksilen Eozin, (a) Kıkırdakta orta düzeyde proteoglikan kaybı, 1. Grup, x200, (b) Kıkırdakta hafif düzeyde proteoglikan kaybı, 2. Grup, x200, (c) Kıkırdakta hafif düzeyde proteoglikan kaybı, 3. Grup, x400, (d) Kıkırdakta vertikal fissur (*kalın ok*) ve süperfisiyal fibrilasyon (*ok başı*), 1. Grup, x200, (e) Kıkırdakt yüzeyinde şiddetli erozyon (*ince oklar*) ve süperfisiyal fibrilasyon (*ok başı*), 2. Grup, x200, (f) Kıkırdakt yüzeyinde şiddetli erozyon (*ince oklar*) ve süperfisiyal fibrilasyon (*ok başı*), 2. Grup, x200, (f) Kıkırdakt

leucocytes were occurred from place to place both in synovial membrane and synovial space, in group 3, generally few lymphocytes in synovial membrane and in several cases few neutrophile leucocytes in the synovial space were determined. Thus, it was determined that synovial inflammation was milder in group 3 compared to group 2 and in Group 2 compared to Group 1 (P<0.01).

DISCUSSION

Arthritis is a dynamic disease process forming as a result of impairment in the normal equilibrium between destruction and restoration events in the joint cartilage and sub-chondrial bone. It is clinically characterised with pain in the joint, local sensitivity, disability in movements, crepitation, sometimes effusion and presence of varying degrees of local inflammation without systemic signs. AA is induced by injection of FCA to rat paw and has become a model frequently used in several studies due to its similarity to RA and Reiter Syndrome in histopathologic views and association with formation of cellmediated immunity ^{1,9}.

An increase in Reactive oxygen species (ROS) is also occured in inflammatory and autoimmune rheumatoic diseases ¹⁷. The role of leucocytes in the pathogenesis of inflammatory destruction and their destruction mechanisms are already known ¹⁸. Cytokines take part in the pathophsiological mechanisms by orienting the inflammatory response ¹⁹. TNF- α , IL-1 β and IL-6 are cytokines that have leucocyte activating effects and the effects of increasing adhesion receptors on astrocytes, endothel cells and leucocytes ²⁰. It is known that the activation of nuclear factor kappa B (NF- κ B) play a role in developing chronic diseases such as rhomatoid arthritis ²¹.

NAC clears free radicals and prevents apoptosis by interacting reactive oxygen radicals and prolongs the life of cells by regulating various protein activities²². It is used for the prevention of inflammatory joint diseases ²³. TNF-α and IL-I which increase in rheumatic disease and are gene products controlled by NF-κB increase the production of phagocytic ROS by stimulating the expression of the NADPH oxidase system components. NAC as an antioxidant and a NF-KB inhibitor interferes with this mechanism by abolishing ROS, the primary inflammatory signal molecule ^{24,25}. It has been stated that low molecular weight antioxidants such as NAC may be effective in the control of injuries resulting from oxidative stress in rheumatic diseases developed by transferring the signal conduction pathways dependent to ROS²⁶. Thus, NAC known to decrease inflammation by preventing the production of cytokins and ROS ^{26,27} was inoculated to an experimental group in this study and it was aimed to compare this group with resveratrol received group.

Kröger et al.²⁶ reported that ROS production by plasma neutrophil and monocytes was inhibited in the group of mice

with arthritis, which was received 100 mg/kg/day NAC for 6 weeks. Tsuji *et al.*²⁷ stated that NAC inhibited plasma TNF- α production more than the inhibitory effect of IL-6 in the study which they have carried out in rat model and they have attributed this to the effect of NAC reducing cytokine production by blocking NF- κ B activation. In this study, no statistical differences were recorded in cytokine levels of NAC received group. Similar effect of NAC on cytokine level was also observed in the study performed by Williams *et al.*²⁸. In this study, it was reported that NAC neither had an effect on NF- κ B activation pathway nor on cytokine production.

Resveratrol is known to have roles in platelet aggregation, lipid peroxidation, inhibition of reactive oxygen and nitrogen radicals, anticarcinogenic and anti-inflammatory effects^{29,30}. Resveratrol also blocks NF- κ B activation pathway and inhibits TNF- α and IL-6 production ³¹. Gonzales and Orlando ³² reported that resveratrol inhibits NF- κ B activation in adipose tissue, therefore cytokine production (TNF- α , IL-1 β and IL-6) reduces and resveratrol can be used in the chronic inflammation of lipocytes. On the other hand, in this study, no statistical changes were observed in the cytokine levels (TNF- α , IL-1 β and IL-6) of the resveratrol received group.

Resveratrol inhibits lipid peroxidation induced by Fhenton's reaction products ³³. NAC is used for the control of injuries resulting from oxidative stress ²⁶, but in the present study, while no statistical differences were observed in NAC received group in serum MDA level an indicator of lipid peroxidation, a decrease (P<0.05) was determined in MDA levels in the resveratrol group. Banji *et al.*³⁴ reported in a similar study that, in arthritis and hepatotoxicity induced by FCA in rats, an elevation was observed in MDA levels, indicator of lipid peroxidation, but curcumin and methotrexate usage decreased this formation. Similarly, Abdin *et al.*³⁵ reported regression in lipid peroxidation by atorvastatin and prednisolone in a similarly induced arthritis model. Also, Bauerova *et al.*³⁶ observed reduction in lipid peroxidation in arthritis by methotrexate and coenzyme Q₁₀ in their study.

ADA is an enzyme which shows a correlation with the numbers of lymphocyte, polymorph nuclear cells and macrophage and has a tendency to show increasing in rheumatoid arthritis ^{37,38}. In the present study, no statistical changes were observed in ADA activity.

Histopathologic results revealed a decrease (P<0.05) in cellularity loss of cartilage and a decrease (P<0.01) in adhesion in resveratrol received group. Regarding orthochromasis with Safranin-O, in both groups (group 2 and group 3) it decreased (P<0.05) compared to arthritis group. Synovial inflammation decreased in both NAS and resveratrol groups (P<0.01). The best recovery was observed in the resveratrol group. Elmali *et al.*³⁹ has also obtained similar histopathological findings in their study in which they induced arthritis using lipopolysaccharide. It has been reported that resveratrol reduced the severity of synovial inflammation and decreased orthochromasis. It was

995

suggested that resveratrol can be alternatively used in inflammatory arthritis. Resveratrol can reduce cartilage erosion and synovial inflammation ¹⁶.

In conclusion resveratrol administration ameliorated MDA level together with histopathological improvement. These data reveals that further studies are required for understanding the effect mechanism of resveratrol and for extending the endication spectrum.

CONFLICT OF **I**NTEREST

We have no protected, financial, occupational or other personal interests in a product, service and/or a company which cold influence the content or opinions presented in the manuscript.

REFERENCES

1. Weichman BM: Rat adjuvant arthritis: A model of chronic inflammation. **In**, Weichman BM (Ed): Pharmacological Methods in the Control of Inflammation. pp. 363-380, Alan R Liss Inc, New York, 1989.

2. Samuelson CO, Griffith MM, Mathews JL, Clegg DO, Ward JR: Susceptibility and resistance to 6-sulfanilamidoindazole- induced arthritis among inbred strains of rats. *Arthritis Rheum*, 27, 689-693, 1984.

3. Theisen PP, Muller, PR: Antirheumatic drug profiles evaluated in the adjuvant arthritis of rats by multiparameter analysis. *Agents Actions*, 42, 50-55, 1994.

4. Oka S, Kamata H, Kamata K, Yagisawa H, Hirata H: N-Acetylcysteine suppresses TNF-induced NF-KB activation through inhibition of InB kinases. *FEBS Lett*, 472, 196-202, 2000.

5. Kim H, Seo J, Roh KH, Lim JW, Kim KH: Suppression of NFKB activation and cytokine production by N-acetylcysteine in pancreatic acinar cells. *Free Radical Biol Med*, 29, 674-683, 2000.

6. Demols A, Van Laethem JL, Quertinmont E, Legros F, Louis H, Le Moine O: N- cetylcysteine decreases severity of acute pancreatitis in mice. *Pancreas*, 20, 161-169, 2000.

7. Sgambato A, Ardito R, Faraglia B, Boninsegna A, Wolf FI, Cittadini A: Resveratrol, a natural phenolic compound, inhibits cell proliferation and prevents oxidative DNA damage. *Mutat Res*, 496, 171-180, 2001.

8. Cenesiz S, Yarim GF, Karabulut AB, Ara C: Changing of antioxidant enzyme activity on the biliary obstructed rats treated with resveratrol. *Deut Tierarztl Woch*, 114, 345-348, 2007.

9. Rainsford KD: Adjuvant polyarthritis in rats: Is this a satisfactory model for screening arthritic drugs. *Agents Actions*, 12, 452-458, 1982.

10. Ozbek H, Tuncer I, Dulger H, Ugras S, Bayram I, Turkdogan K, Uygan I: E vitamini, N-asetil sistein, Penisilin-G ve *Urtica dioica* L'nin phalloidin toksisitesi üzerine etkileri. *Van Tip Derg*, 12: 16-21, 2005.

11. Hascalik S, Celik O, Turkoz Y, Hascalik M, Cigremis Y, Mizrak B, Yologlu S: Resveratrol, a red wine constituent polyphenol, protects from ischemiareperfusion damage of the ovaries. *Gynecol Obstet Inves*, 57, 218-223, 2004.

12. Giusti G: Adenosine deaminase. In, Bergmeyer HV (Ed): Methods of Enzymatic Analysis. pp. 1092-1099, Academic Pres, New York, USA, 1974.

13. Yoshoiko T, Kawada K, Shimada T: Lipid peroxidation in maternal and cord blood and protective mechanism against activeoxygen toxicity in the blood. *Am J Obstet Gynecol*, 135, 372-376, 1979.

14. Salter RB, Bell RS, Keeley FW: The protective effect of continuous passive motion on living articular cartilage in acute septic arthritis: An experimental investigation in the rabbit. *Clin Orthop Relat R*, 159, 223-247, 1981.

15. Plater-Zyberk C, Joosten LAB, Helsen MMA, Sattonet-Roche P, Siefired C, Alouani S, Loo FAJ, Graber P, Aloni S, Crillo R, Lubberts E, Dinarello CA, Berg WB, Chatchko Y: Terapeutic effect of neutralizing endogenous IL-18 activity in the collogen-induced model of arthritis. *J Clin Invest*, 108, 1825-1832, 2001.

16. Elmali N, Esenkaya I, Harma A, Ertem K, Turkoz Y, Mizrak B: Effect of resveratrol in experimental osteoarthritis in rabbits. *Inflamm Res*, 54, 158-162, 2005.

17. Miesel R, Zuber M, Hartung R, Hass R, Kröger H: Total radical-trapping antioxidative capacity of plazma and whole blood chemiluminescence in patients with inflammatory autoimmune diseases. *Redox Rep,* 1, 323-330, 1995.

18. Sarıbas O: Serebral iskemide inflamasyon ve sitokinler. *Türk Nörol Derg*, 1, 9-16, 1999.

19. Benveniste EN: Inflammatory cytokines within the central nervous system: sources, function, and mechanism of action. *Am J Physiol*, 263, 1-16, 1992.

20. Clark WM, Rinker LG, Lessov NS, Hazel K, Hill JK, Stenzel-Poore M, Eckenstein F: Lack of interleukin-6 expression is not protective against focal central nervous system ischemia. *Stroke*, 31, 1715-1720, 2000.

21. Miagkov AV, Kovalenko DV, Brown CE, Didsbury JR, Cogswell JP, Stimpson SA, Baldwin AS, Makarov SS: NF-kB activation provides the potential link between inflammation and hyperplasia in the arthritic joint. *Proc Natl Acad Sci USA*, 95, 13859-13864, 1998.

22. Howard RJMW, Blake DR, Pall H, Williams A, Green ID: Allopurinol/ Nacetylcysteine for carbon monoxide poisoning. *Lancet*, 2, 628-629, 1987.

23. Kalebic T, Kinter A, Poli G, Anderson ME, Meister A, Fauci AS: Suppressi on of human immunodeficiency virus expression in chronically infected monocytic cells by glutathione, glutathione ester, and N-acetylcysteine. *Proc Natl Acad Sci USA*, 88, 986-990, 1991.

24. Fong KY, Boey ML, Koh WH, Feng PH: Cytokine concentrations in the synovial fluid and plasma of rheumatoid arthritis patients: Correlation with bony erosions. *Clin Exp Rheumatol*, 12, 55-58, 1994.

25. Umeki S: Activation factors of neutrophil NADPH oxidase complex. *Life Sci*, 55, 1-13, 1994.

26. Kröger H, Miese R, Dietrich A, Ohde M, Altrichter S, Braun C, Ockenfels H: Suppression of type II collagen-induced arthritis by *N*-acetyl-l-cysteine in mice. *Gen Pharmacol*, 29, 671-674, 1997.

27. Tsuji F, Miyake Y, Aono H, Kawashima Y, Mita S: Effects of bucillamine and N-acetyl-l-cysteine on cytokine production and collagen-induced arthritis (CIA). *Clin Exp Immunol*, 115, 26-31, 1999.

28. Williams LM, Lali F, Willetts K, Balague C, Godessart N, Brennan F, Feldmann M, Foxwell BMJ: Rac mediates TNF-induced cytokine production via modulation of NF-KB. *Mol Immunol*, 45, 2446-2454, 2008.

29. Feng L, Jin Jian J, Zhang LF, Yan T, Tao W: Analysis of the resveratrolbinding protein using phage-displayed random peptide library. *Acta Bioch Bioph Sin*, 38, 342-349, 2006.

30. Murcia MA, Martfnez-Tomi M: Antioxidant activity of resveratrol compared with common food additives. J Food Protect, 64, 379-384, 2001.

31. Martinez J, Moreno JJ: Effect of resveratrol, a natural polyphenolic compound, on reactive oxygen species and prostaglandin production. *Biochem Pharmacol*, 59, 865-870, 2000.

32. Gonzales AM, Orlando RA: Curcumin and resveratrol inhibit nuclear factor-kappaB-mediated cytokine expression in adipocytes. *Nutrition & Metabolism*, 5, 17, 2008.

33. de la Lastra CA, Villegas I: Resveratrol as an antioxidant and prooxidant agent: mechanisms and clinical implications. *Biochem Soc T*, 35, 1156-1160, 2007.

34. Banji D, Pinnapureddy J, Banji OJF, Saidulu A, Hayath MS: Synergistic activity of curcumin with methotrexate in ameliorating Freund's Complete Adjuvant induced arthritis with reduced hepatotoxicity in experimental animals. *Eur JPharmacol* 668 (1-2): 293-98, 2011.

35. Abdin AA, Abd EI-Halim MS, Hedeya SE, EI-Saadany AA: Effect of atorvastatin with or without prednisolone on Freund's adjuvant induced-arthritis in rats. *Eur J Pharmacol*, 676 (1-3): 34-40, 2012.

36. Bauerova K, Paulovicova E, Mihalova D, Drafi F, Strosova M, Mascia C, Biasi F, Rovensky J, Kucharska J, Gvozdjakova A, Ponist S: Combined

methotrexate and coenzyme CoQ_{10} therapy in adjuvant-induced arthritis evaluated using parameters of inflammation and oxidative stress. *Acta Biochim Pol*, 57 (3): 347-354, 2010.

37. Riantawan P, Chaowalit P, Wongsangiem M, Rojanaraweewong P: Diagnostic value of pleural fluid adenosine deaminase in tuberculous pleuritis with reference to HIV coinfection and a Bayesian analysis. *Chest,*

116, 97-103, 1999.

38. Ocana I, Ribera E, Martinez-Vazguez JM, Ruiz I, Bejarano E, Pigrau C, Pahissa A: Adenosine deaminase activity in rheumatoid pleural effusion. *Ann Rheum Dis*, 47, 394-397, 1988.

39. Elmali N, Baysal O, Harma A, Esenkaya I, Mizrak B: Effects of resveratrol in inflammatory arthritis. *Inflammation*, 30, 1-6, 2007.